Near the center of the temporal surface of the [zygomatic bone](#) is the zygomaticotemporal (ZT) foramen for the transmission of the [zygomaticotemporal nerve](#).



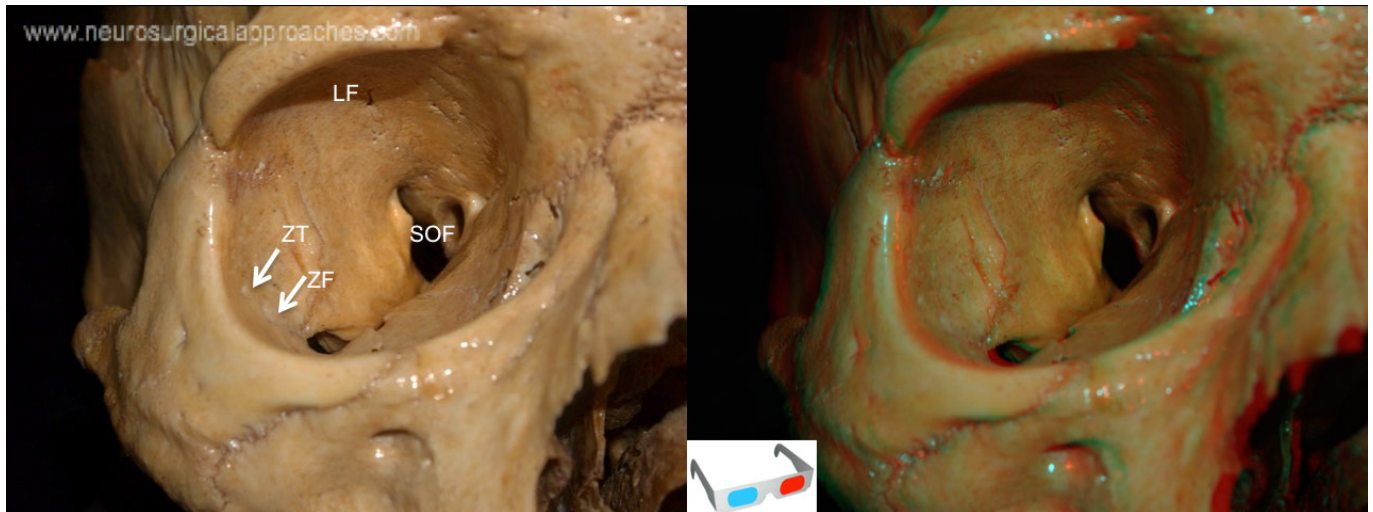

<http://www.3dneuroanatomy.com/wp-content/uploads/2014/12/orb4.jpg>

From:

<https://neurosurgerywiki.com/wiki/> - **Neurosurgery Wiki**

Permanent link:

https://neurosurgerywiki.com/wiki/doku.php?id=zygomaticotemporal_foramen

Last update: **2024/06/07 02:49**

