The zygomaticofrontal suture (or [frontozygomatic suture](#)) is the cranial suture between the zygomatic bone and the frontal bone. The suture can be palpated just lateral to the eye.



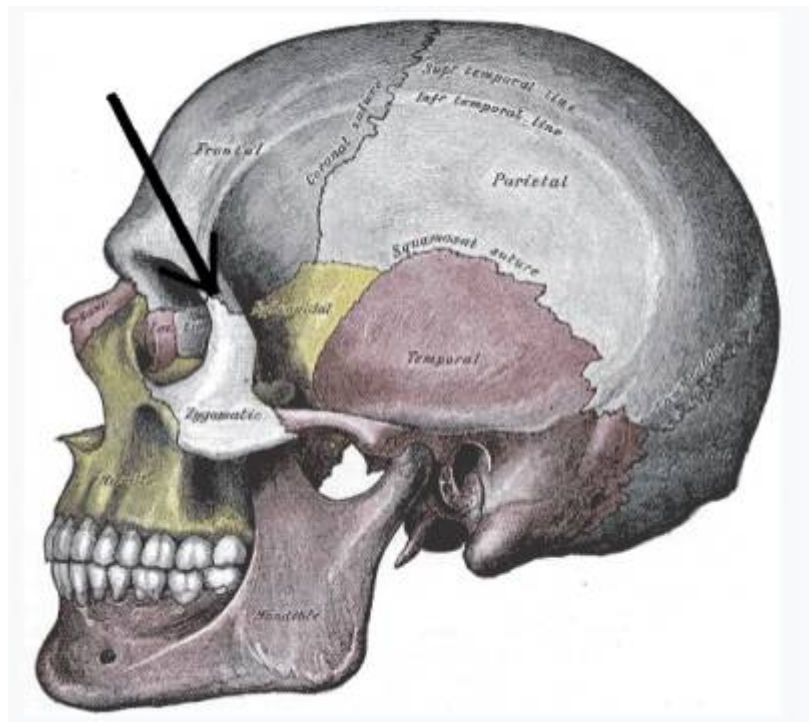

From:

<https://neurosurgerywiki.com/wiki/> - Neurosurgery Wiki

Permanent link:

https://neurosurgerywiki.com/wiki/doku.php?id=zygomaticofrontal_suture

Last update: **2024/06/07 02:54**

