Zygomaticofacial foramen (ZF)

The malar surface of the [zygomatic bone](#) is convex and perforated near its center by a small aperture, the zygomaticofacial foramen, for the passage of the [zygomaticofacial nerve](#) and vessels; below this foramen is a slight elevation, which gives origin to the Zygomaticus.



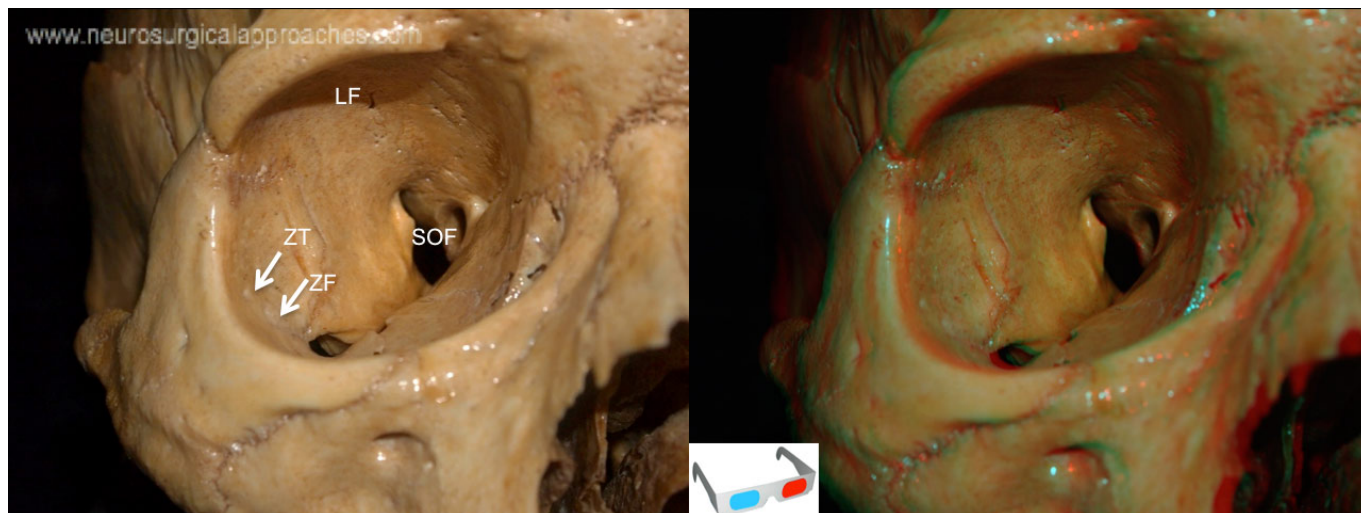

<http://www.3dneuroanatomy.com/wp-content/uploads/2014/12/orb4.jpg>

From:

<https://neurosurgerywiki.com/wiki/> - **Neurosurgery Wiki**

Permanent link:

https://neurosurgerywiki.com/wiki/doku.php?id=zygomaticofacial_foramen

Last update: **2024/06/07 02:52**

