Uvula



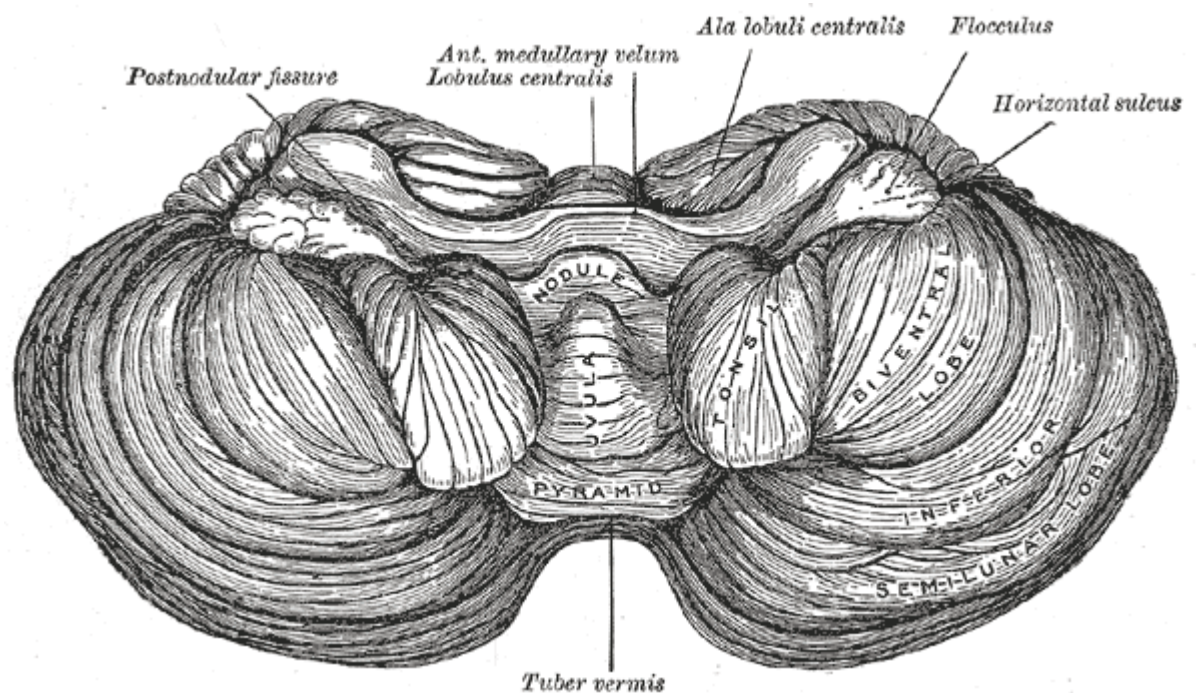

The uvula (uvular lobe) forms a considerable portion of the inferior **vermis**; it is separated on either side from the tonsil by the **sulcus valleculae**, at the bottom of which it is connected to the tonsil by a ridge of gray matter, indented on its surface by shallow furrows, and hence called the furrowed band.

From:

<https://neurosurgerywiki.com/wiki/> - Neurosurgery Wiki

Permanent link:

<https://neurosurgerywiki.com/wiki/doku.php?id=uvula>

Last update: **2024/06/07 03:00**

