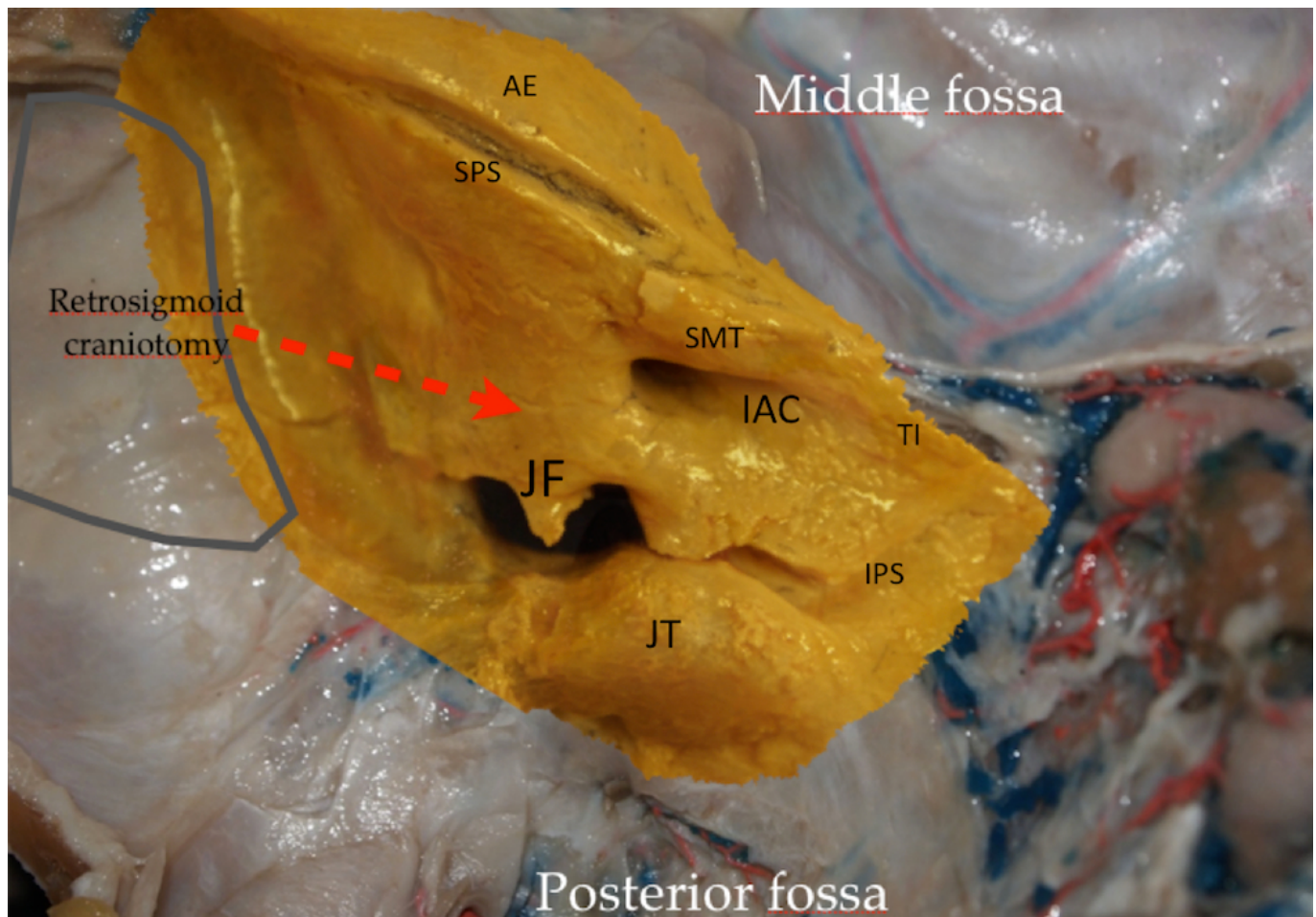




AE: Arcuate eminence; IAC: Internal acoustic canal; IPS: Inferior petrosal sinus; JF: Jugular foramen; JT: Jugular tubercle; SMT: Suprameatal tubercle ; SPS: Superior petrosal sinus ; TI: Trigeminal impression.

From:

<https://neurosurgerywiki.com/wiki/> - Neurosurgery Wiki

Permanent link:

https://neurosurgerywiki.com/wiki/doku.php?id=trigeminal_impression

Last update: 2024/06/07 02:55

