

Thoracic 7 spine fracture

74-year-old male who does not know what happened to him. Apparently unwitnessed syncope, Incised blunt wound on the scalp.

[AOSpine thoracolumbar spine injury classification system Subtype A3.](#)



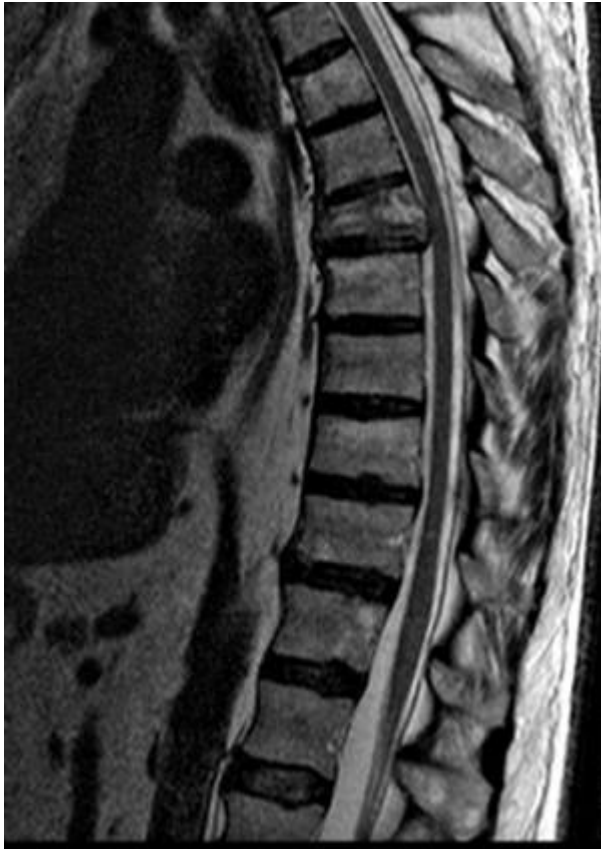

From:

<https://neurosurgerywiki.com/wiki/> - **Neurosurgery Wiki**

Permanent link:

https://neurosurgerywiki.com/wiki/doku.php?id=thoracic_7_spine_fracture

Last update: **2024/06/07 02:48**

