Superior vermian vein



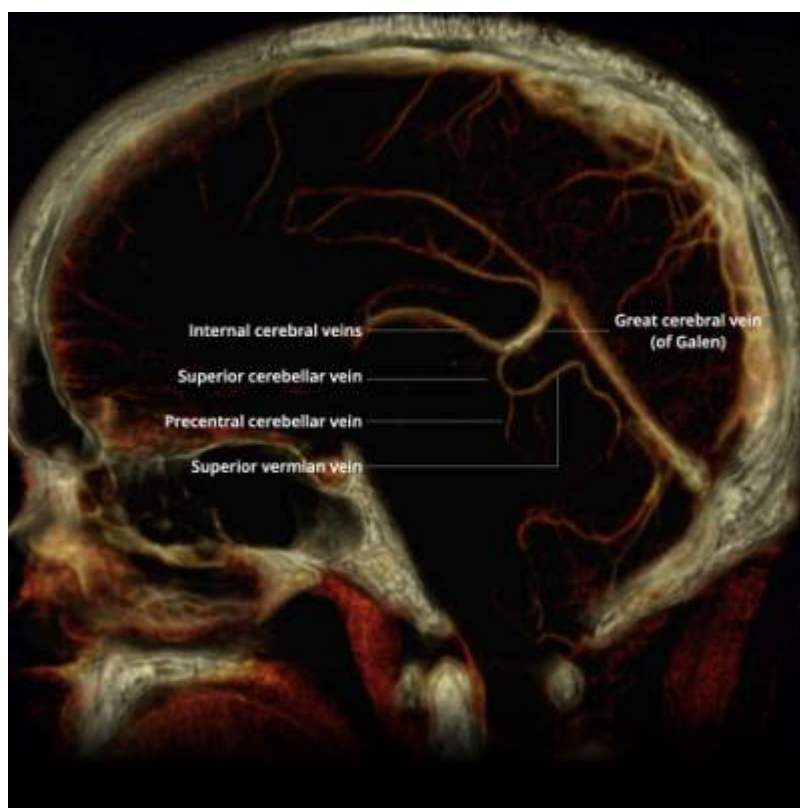

A vein on the upper surface of the vermis, that ends in the [internal cerebral vein](#) and drains part of the upper cerebellum

The [precentral cerebellar vein](#) and [superior vermian vein](#) enter the [vein of Galen](#) from below and are fused in almost half of all studied patients, creating a third vessel by the name of the [superior cerebellar vein](#) ¹⁾

¹⁾

Krogager ME, Jespersen B, Mathiesen TI, Benndorf G. Three underdogs among galenic veins: anatomical analysis and literature review of surgical relevant veins in the quadrigeminal cistern. Neurosurg Rev. 2022 Aug 10. doi: 10.1007/s10143-022-01842-z. Epub ahead of print. PMID: 35947231.

From:
<https://neurosurgerywiki.com/wiki/> - **Neurosurgery Wiki**

Permanent link:
https://neurosurgerywiki.com/wiki/doku.php?id=superior_vermian_vein

Last update: **2024/06/07 02:59**

