Superior choroidal vein



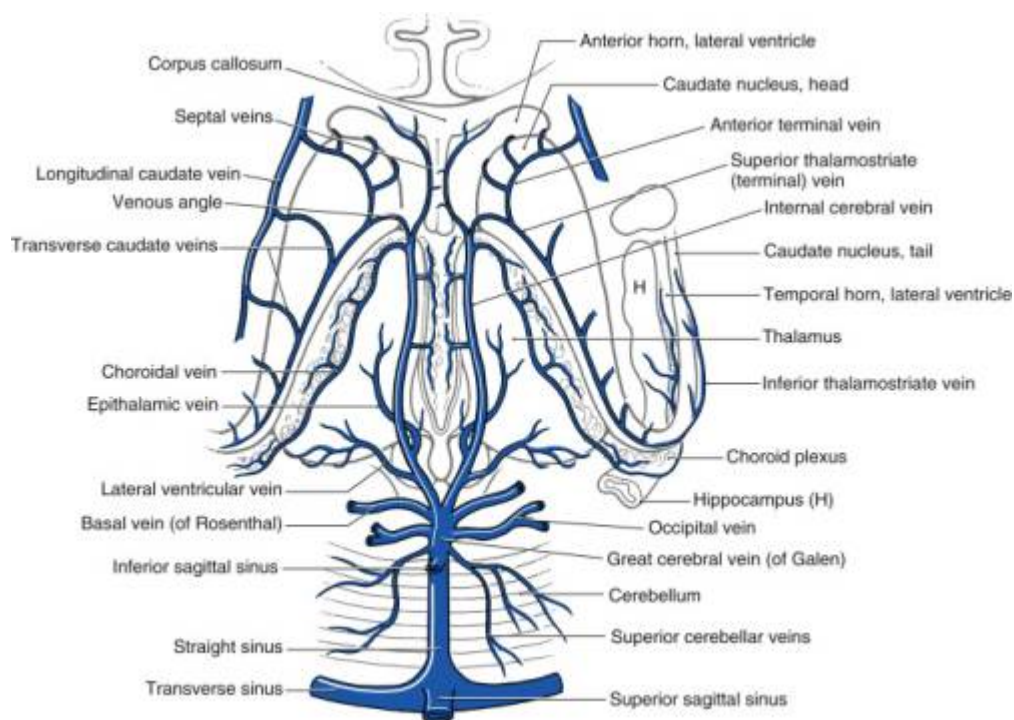

The **anterior caudate vein** and the **superior choroidal veins** cross the lateral wall of the **ventricle** and join the **thalamostriate vein** at its anterior edge ¹⁾.

¹⁾

Rhoton ALJ (2003) The lateral and third ventricle. In: Apuzzo MLJ (ed) Rhoton's cranial anatomy and surgical approaches. Lippincott Williams and Wilkins, pp 238–251

From:

<https://neurosurgerywiki.com/wiki/> - **Neurosurgery Wiki**

Permanent link:

https://neurosurgerywiki.com/wiki/doku.php?id=superior_choroidal_vein

Last update: **2024/06/07 02:49**

