Superficial palmar arch

The superficial palmar arch (superficial volar arch; arcus volaris superficialis) is formed by the **ulnar artery**, and is usually completed by a branch from the a. volaris indicis radialis, but sometimes by the superficial volar or by a branch from the **princeps pollicis artery** of the **radial artery**.



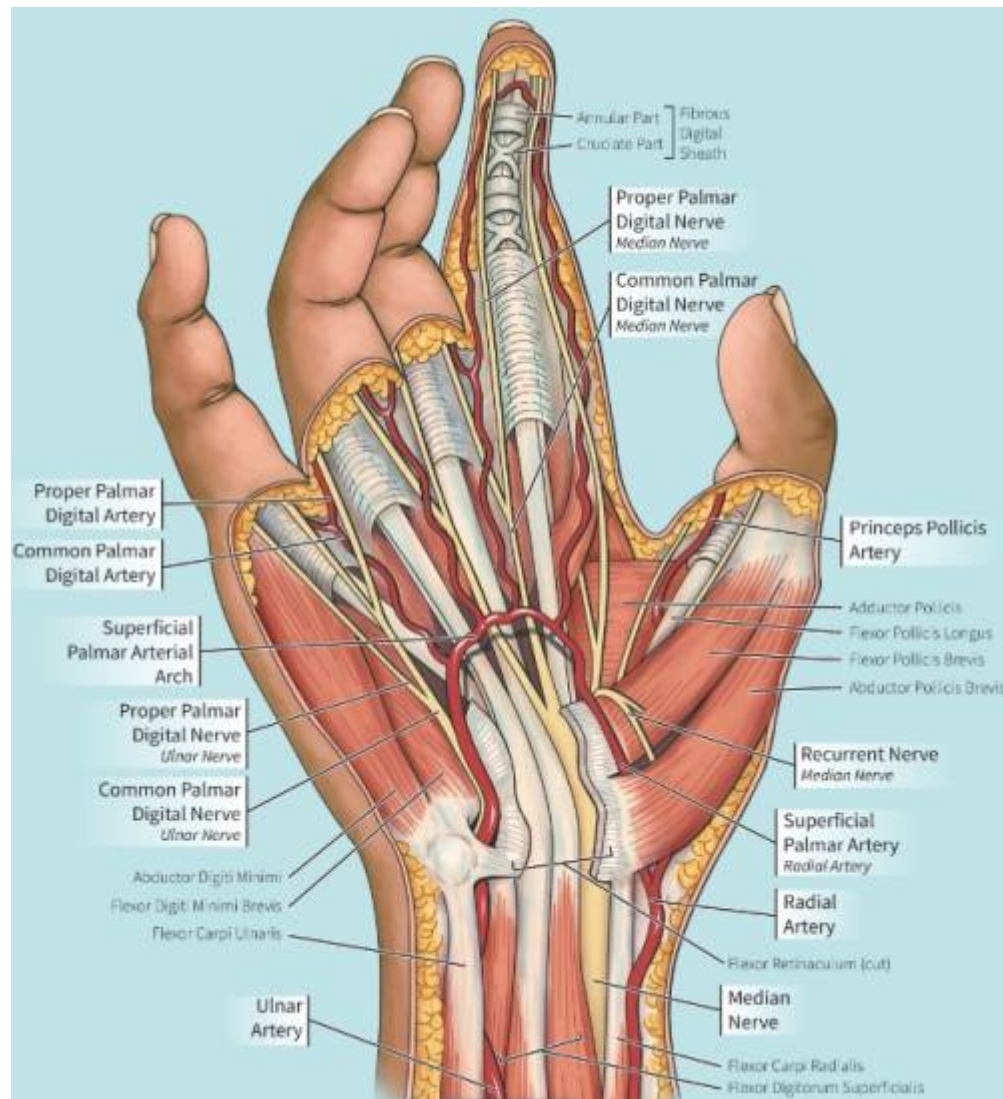

From:

<https://neurosurgerywiki.com/wiki/> - **Neurosurgery Wiki**

Permanent link:

https://neurosurgerywiki.com/wiki/doku.php?id=superficial_palmar_arch

Last update: **2024/06/07 02:51**

