Superciliary arch (SCA)



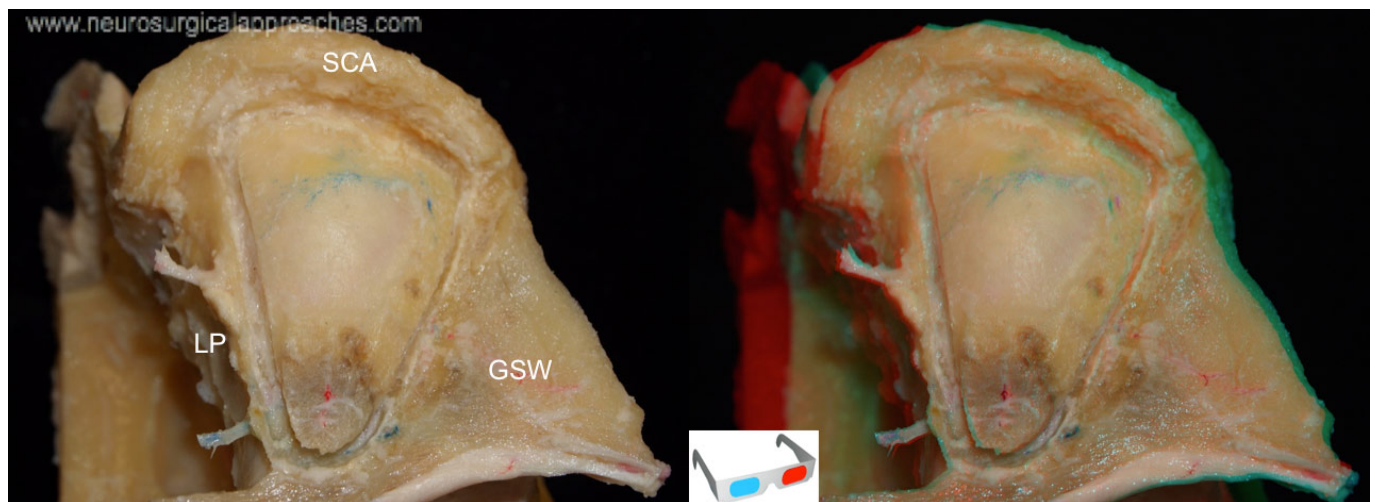

<http://www.3dneuroanatomy.com/wp-content/uploads/2014/12/orb17.jpg>

The [supraorbital ridge](#) or brow ridge, known as superciliary arches in medicine, refers to a bony ridge located above the eye sockets of all primates. In *Homo sapiens sapiens* (modern humans) the eyebrows are located on their lower margin.

see [Superciliary approach](#)

From:

<https://neurosurgerywiki.com/wiki/> - **Neurosurgery Wiki**

Permanent link:

https://neurosurgerywiki.com/wiki/doku.php?id=superciliary_arch

Last update: **2024/06/07 02:54**

