A thin longitudinal band of nerve fibers accompanied by gray matter running along the surface of the **corpus callosum** on either side of the median line.



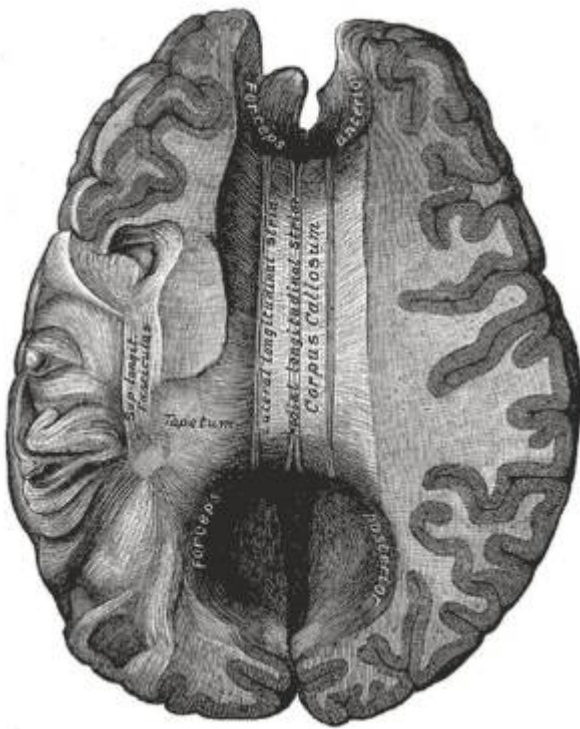

From:

<https://neurosurgerywiki.com/wiki/> - **Neurosurgery Wiki**

Permanent link:

https://neurosurgerywiki.com/wiki/doku.php?id=stria_longitudinalis_medialis

Last update: **2024/06/07 02:58**

