Stephanion



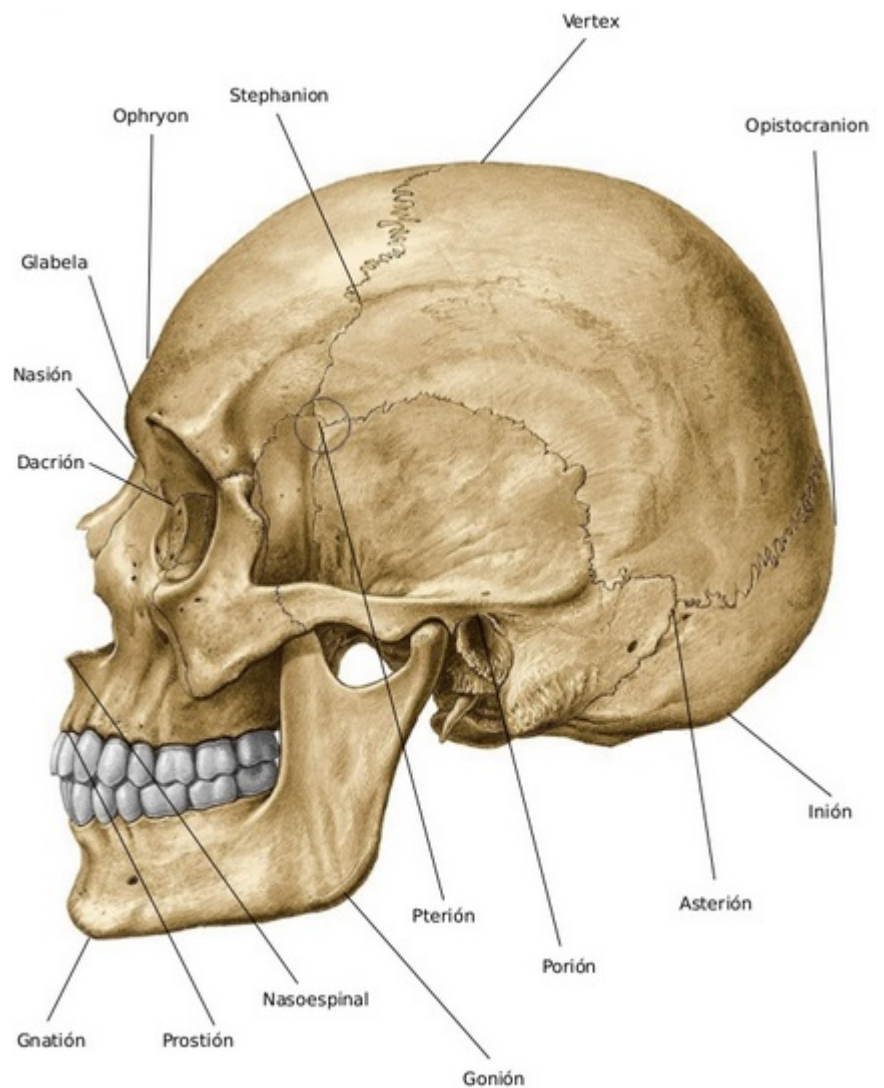

The point where the upper temporal line cuts the [coronal suture](#) is named the stephanion.

From:

<https://neurosurgerywiki.com/wiki/> - **Neurosurgery Wiki**

Permanent link:

<https://neurosurgerywiki.com/wiki/doku.php?id=stephanion>

Last update: **2024/06/07 02:55**

