Sacral promontory

The inwardly projecting anterior part of the body of the first [sacral vertebra](#).

The [Scoliosis research society](#) (SRS) has previously described ¹⁾ normal [sagittal balance](#) as occurring when a [plumb line](#) drawn from the centre of the body of C7 lies within ± 2 cm of the [sacral promontory](#).



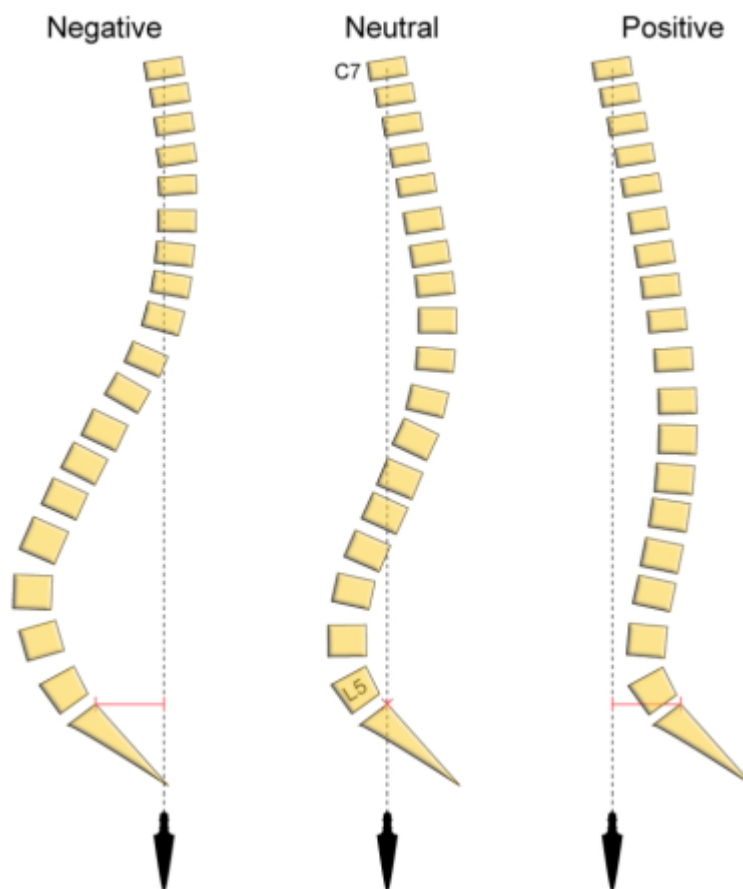

¹⁾

Scoliosis Research Society. White paper on sagittal plane alignment

From:

<https://neurosurgerywiki.com/wiki/> - **Neurosurgery Wiki**

Permanent link:

https://neurosurgerywiki.com/wiki/doku.php?id=sacral_promontory

Last update: **2024/06/07 02:57**

