Sacral Ala

Ala of [sacrum](#) is a large triangular surface on either side of the sacral base, continuous with iliac fossa (akin to adapted and joined transverse and costal processes elsewhere spine)



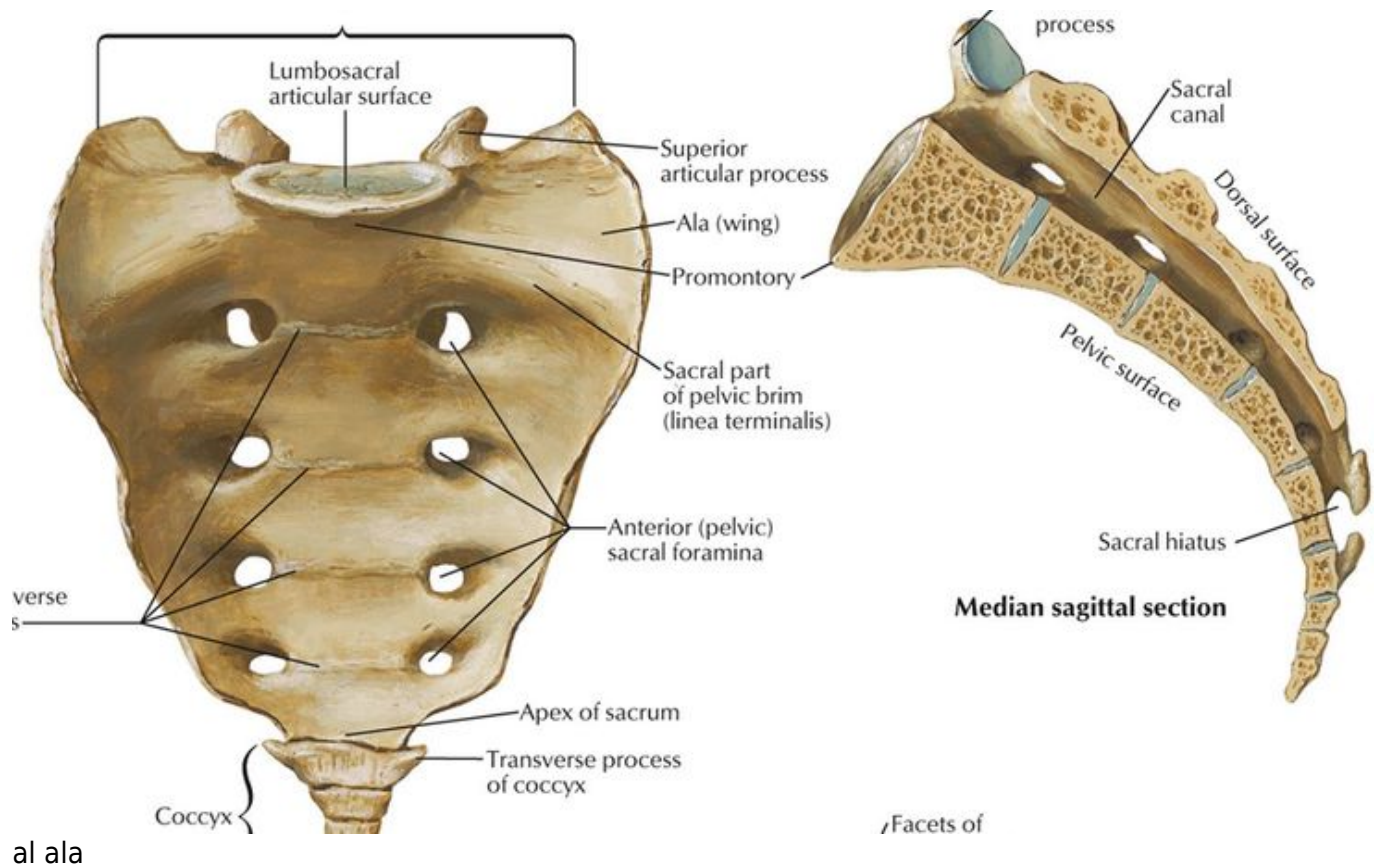

From:

<https://neurosurgerywiki.com/wiki/> - **Neurosurgery Wiki**

Permanent link:

https://neurosurgerywiki.com/wiki/doku.php?id=sacral_ala

Last update: **2024/06/07 02:55**

