

Redlund-Johnell criteria,¹⁾.

The Redlund-Johnell Criterion is the distance between the inferior margin of C2 vertebral body and a line drawn from the posterior tip of the hard palate (white arrow) to the caudal cortical margin of the occiput (McGregor Line).



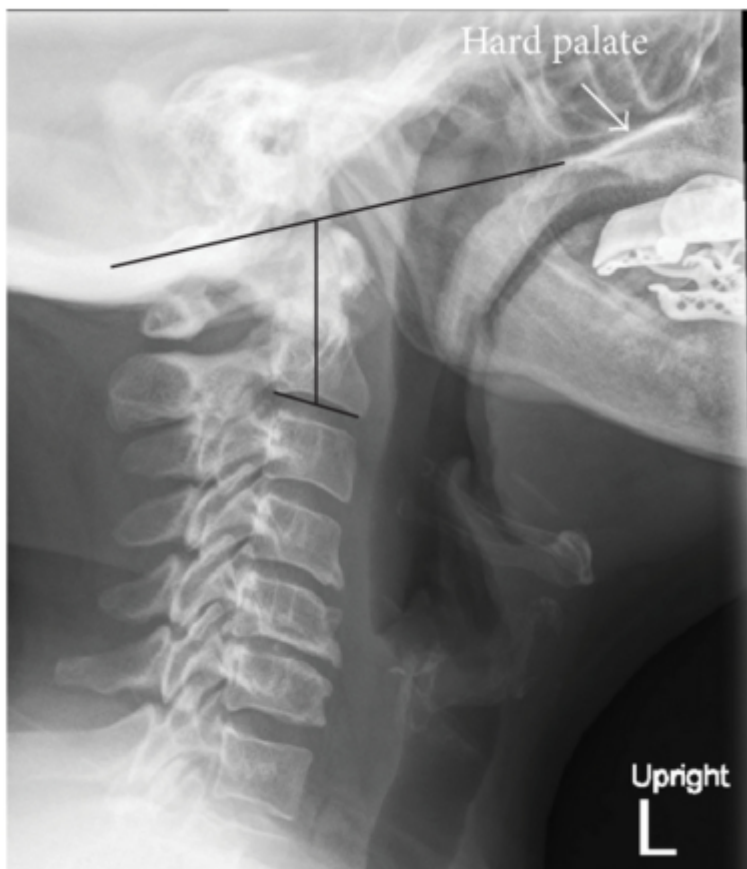

¹⁾

Redlund-Johnell I, Pettersson H. Radiographic measurements of the cranio-vertebral region. Designed for evaluation of abnormalities in rheumatoid arthritis. Acta Radiol Diagn (Stockh). 1984; 25:23-28

From:

<https://neurosurgerywiki.com/wiki/> - **Neurosurgery Wiki**

Permanent link:

https://neurosurgerywiki.com/wiki/doku.php?id=redlund-johnell_criteria

Last update: **2024/06/07 02:51**

