a narrow notch between the cerebellar hemispheres posteriorly, occupied by the falx cerebelli.

Synonym(s): incisura cerebelli posterior, marsupial notch, posterior notch of cerebellum



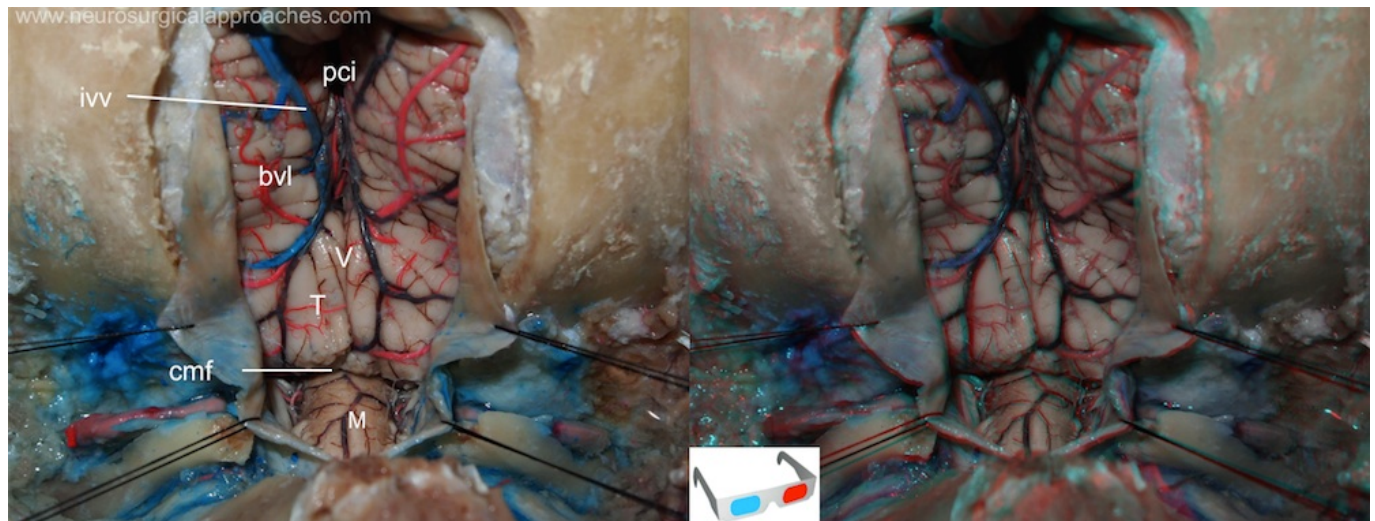

<http://www.3dneuroanatomy.com/wp-content/uploads/2013/03/tva9.jpg>

bvl: biventral lobule; cmf: cerebellomedullary fissure Ivv: inferior vermin vein; pci: posterior cerebellar notch or incisura; T: tonsil; V: vallecula of the cerebellum; M: medulla.

From:

<https://neurosurgerywiki.com/wiki/> - **Neurosurgery Wiki**

Permanent link:

https://neurosurgerywiki.com/wiki/doku.php?id=posterior_cerebellar_notch

Last update: **2024/06/07 02:58**

