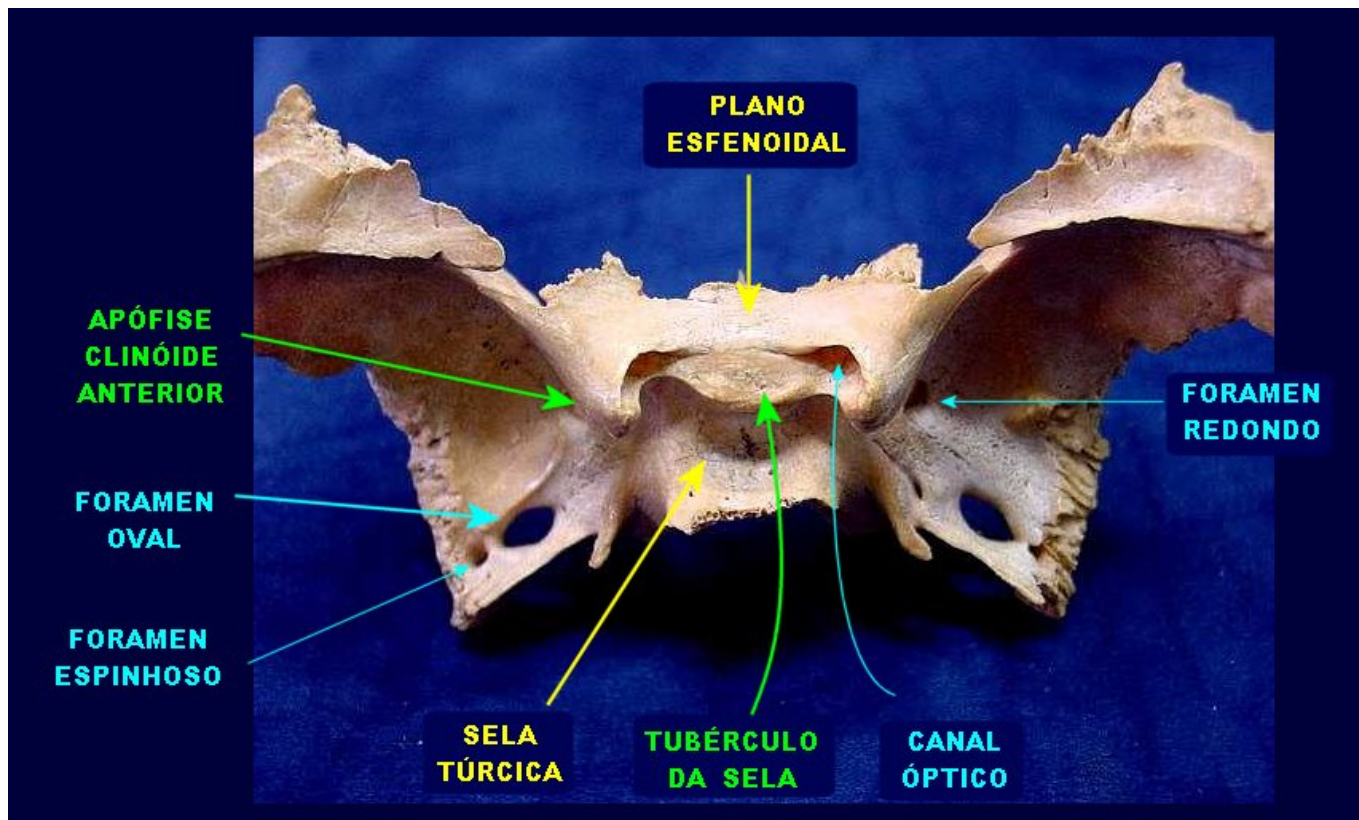




[http://www.google.es/imgres?imgurl=http://anatpat.unicamp.br/Dsc85749%2B%2B.jpg&imgrefurl=http://anatpat.unicamp.br/bineuesfenoide.html&h=514&w=854&sz=93&tbnid=anVFXhRt ITEEM:&tbnh=61&tbnw=102&zoom=1&usg=\\_\\_cYvVuP6wfMWtUdnFBKa5DX85vMQ=&hl=es&sa=X&ei=3n1DULPBFeqP0AXR34HABQ&ved=0CEUQ9QEwBg&dur=408](http://www.google.es/imgres?imgurl=http://anatpat.unicamp.br/Dsc85749%2B%2B.jpg&imgrefurl=http://anatpat.unicamp.br/bineuesfenoide.html&h=514&w=854&sz=93&tbnid=anVFXhRt ITEEM:&tbnh=61&tbnw=102&zoom=1&usg=__cYvVuP6wfMWtUdnFBKa5DX85vMQ=&hl=es&sa=X&ei=3n1DULPBFeqP0AXR34HABQ&ved=0CEUQ9QEwBg&dur=408)

From:  
<https://neurosurgerywiki.com/wiki/> - Neurosurgery Wiki

Permanent link:  
[https://neurosurgerywiki.com/wiki/doku.php?id=plano\\_esfenoidal](https://neurosurgerywiki.com/wiki/doku.php?id=plano_esfenoidal)

Last update: 2025/03/10 15:11

