Periorbita



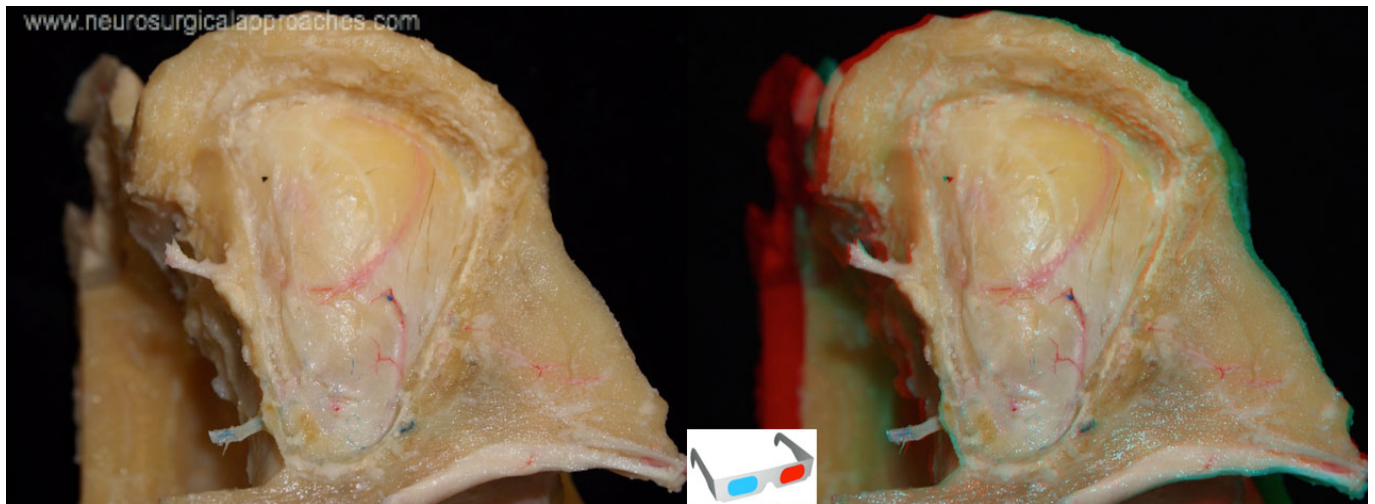

<http://www.3dneuroanatomy.com/wp-content/uploads/2014/12/orb18.jpg>

Fascial sheet that encloses the eyeball and its muscles that is continuous medially with the periosteum of the bones forming the orbit. All the structures contained inside the periorbita are surrounded of fat.

From:

<https://neurosurgerywiki.com/wiki/> - **Neurosurgery Wiki**

Permanent link:

<https://neurosurgerywiki.com/wiki/doku.php?id=periorbita>

Last update: **2024/06/07 02:55**

