

Orbital RIM

- Superior orbital rim -> frontal bone.
- Inferior orbital rim -> maxillary bone medially and zygomatic bone laterally.
- Medial orbital rim -> Frontal process of maxilla
- Lateral orbital rim -> Zygoma
- In Medial 1/3rd of Superior orbital rim } Supraorbital notch. (supraorbital nerve & artery passes to forehead)



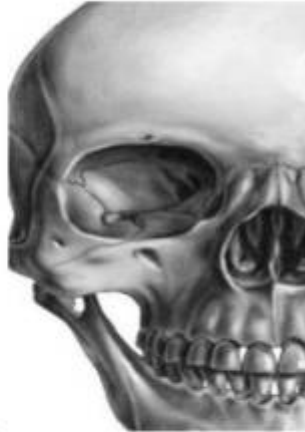

From:

<https://neurosurgerywiki.com/wiki/> - **Neurosurgery Wiki**

Permanent link:

https://neurosurgerywiki.com/wiki/doku.php?id=orbital_rim

Last update: **2024/06/07 02:50**

