Punto medio en el borde posterior del foramen magnum.



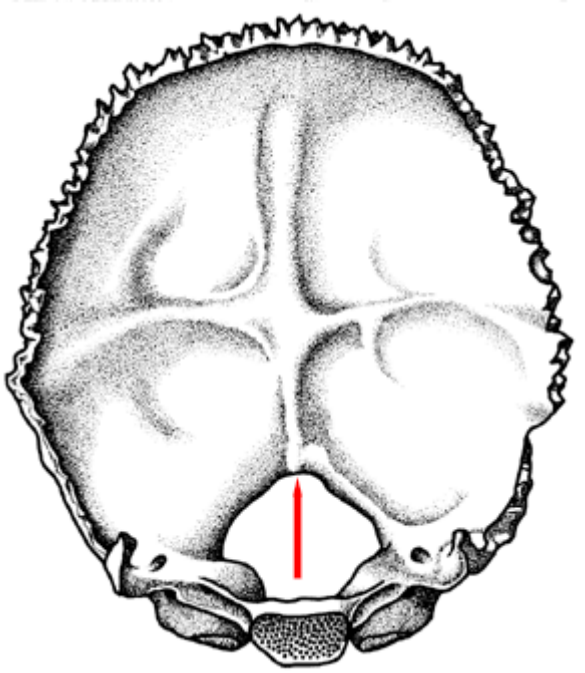

From:

<https://neurosurgerywiki.com/wiki/> - **Neurosurgery Wiki**

Permanent link:

<https://neurosurgerywiki.com/wiki/doku.php?id=opistion>

Last update: **2025/03/10 15:18**

