Omohyoid muscle



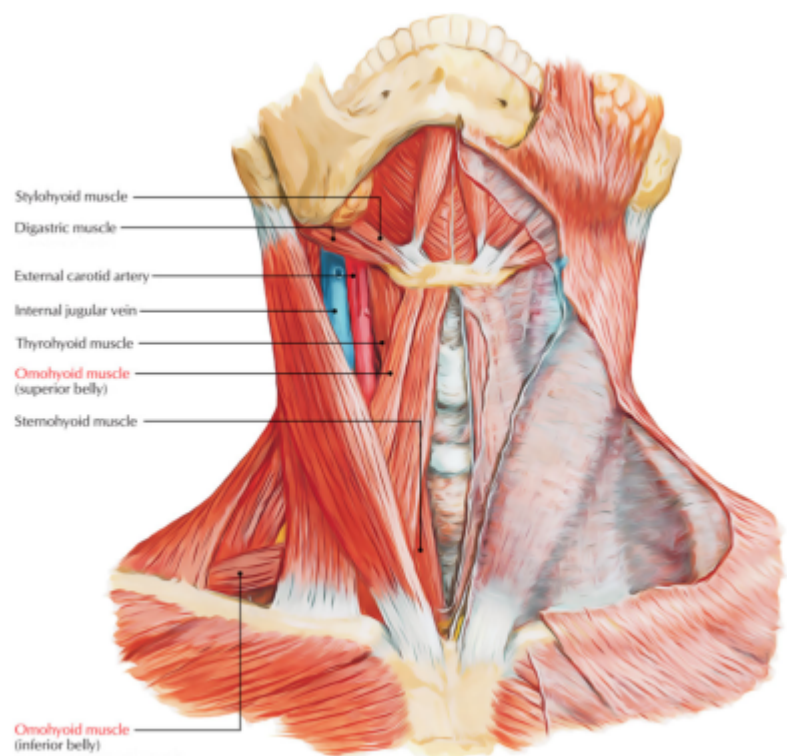

Typically, the [internal carotid artery](#) is found within the [carotid triangle](#), which is bounded by the [sternocleidomastoid muscle](#), [omohyoid muscle](#) and posterior digastric muscles.

From:

<https://neurosurgerywiki.com/wiki/> - **Neurosurgery Wiki**

Permanent link:

https://neurosurgerywiki.com/wiki/doku.php?id=omohyoid_muscle

Last update: **2024/06/07 02:55**

