

Occipital lobe tumor

- [Transient cortical blindness following occipital lobe retraction in a pineal region meningioma resection](#)
- [Occurrence Rates of Delirium in Brain Tumor Patients: A Systematic Review and Meta-Analysis](#)
- [Hybrid Therapy for Newly Diagnosed and Recurrent Glioblastoma: Staged Procedure Integrating Open Surgical Resection With Laser Interstitial Thermal Therapy](#)
- [Clinicopathological features of EBV-positive polymorphic B-cell lymphoproliferative disorders involving central nervous system in people living with HIV](#)
- [m6A-lncRNA landscape highlights reduced levels of m6A modification in glioblastoma as compared to low-grade glioma](#)
- [The clinical characteristics, treatment and prognosis differences between occipital brain tumors with venous flow obstruction and occipital brain tumors without venous flow obstruction](#)
- [Chronic expanding hematoma following Gamma Knife irradiation for primary central nervous system lymphoma: illustrative case](#)
- [FAPI-avid Lesions in the Brain: A Case Report on 99mTc-FAPI-46 Scintigraphy in Glioblastoma Multiforme](#)



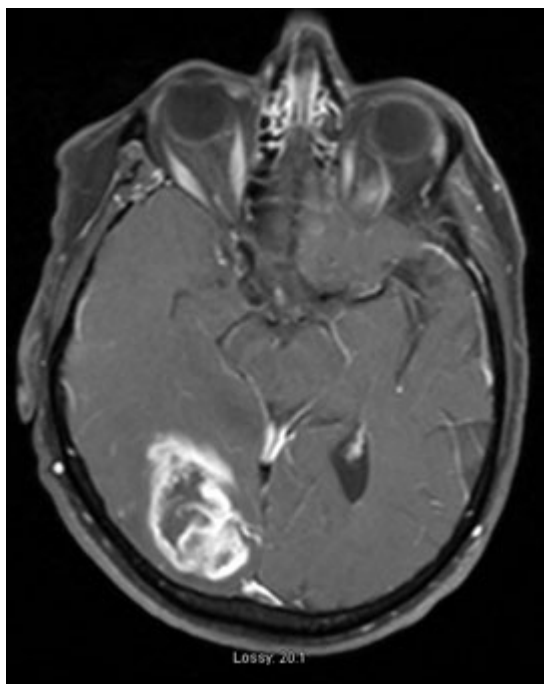

MRI scan of patient presenting with a left [homonymous hemianopsia](#) from a right [occipital](#) lesion.

see [Occipital lobe glioma](#).

see [Occipital lobe metastases](#)

A tumor in the [occipital lobe](#) of the brain can cause total or partial [blindness](#), misinterpretation of visual information, poor reading comprehension, and [seizures](#).

Treatment

[Occipital lobe tumor treatment](#)

From:

<https://neurosurgerywiki.com/wiki/> - **Neurosurgery Wiki**

Permanent link:

https://neurosurgerywiki.com/wiki/doku.php?id=occipital_lobe_tumor

Last update: **2024/06/07 02:50**

