

Occipital craniotomy

- [Endoscopic subdural membranectomy for multi-septated chronic subdural hematoma: Finding a safe solution when middle meningeal artery embolization is not feasible](#)
 - [Coexistence of Charles Bonnet Syndrome and occipital epilepsy: A diagnostic challenge](#)
 - [A Natural Course From Primary Intraocular Lymphoma to Brain Lymphoma in Four Years According to Patient's Choice](#)
 - [Changes in cortical delta power during chronic invasive epilepsy monitoring](#)
 - [Optimizing Intracerebral Hemorrhage Management and Interhospital Transfer With Viz ICH Plus AI Technology](#)
 - [FAPI-avid Lesions in the Brain: A Case Report on 99mTc-FAPI-46 Scintigraphy in Glioblastoma Multiforme](#)
 - [Repetitive subarachnoid hemorrhage caused by fracture of titanium mesh used in cranioplasty in the posterior cranial fossa: illustrative case](#)
 - [Unveiling the hidden danger: a rachnoid cyst in the fourth ventricle: a rare case report and review of the literature](#)
-
-

Indications

[Occipital lobe glioma surgery](#)

[Occipital lesion](#). [Occipital epidural hematoma...](#)

[Cerebellar metastases surgery...](#)

Position

[Sitting position](#)

[Semisitting position](#)

[Park bench position](#)

[Prone position](#)

Craniotomy

[Suboccipital craniotomy](#).

see [Parietooccipital craniotomy](#).





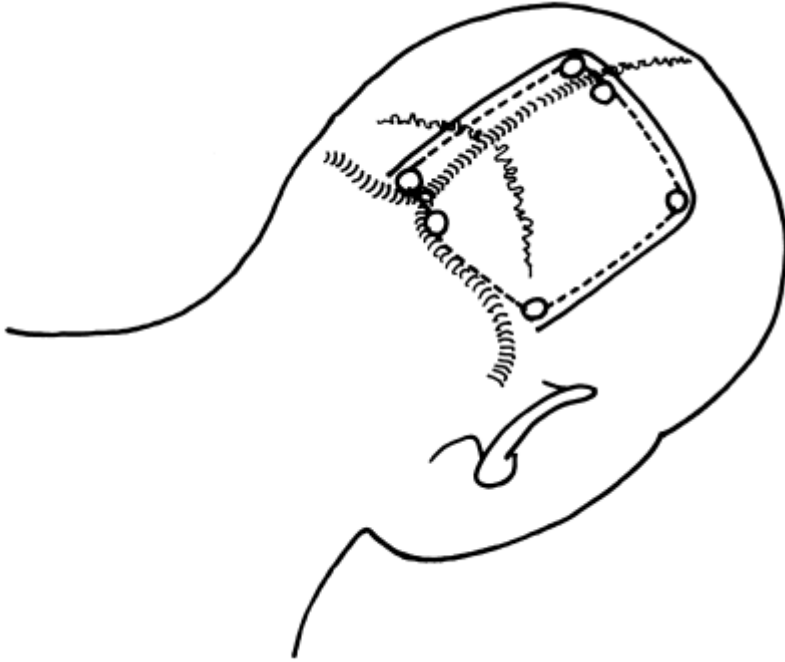

Videos

[Occipital Craniotomy and Resection of a Peritorcular/Parafalcine Meningioma](#)

Occipital craniotomy for epidural hematoma evacuation

<html><iframe width="480" height="385" src="https://videotorium.hu/en/embed/5772" frameborder="0" allowfullscreen="allowfullscreen"></iframe></html>

From:

<https://neurosurgerywiki.com/wiki/> - **Neurosurgery Wiki**

Permanent link:

https://neurosurgerywiki.com/wiki/doku.php?id=occipital_craniotomy

Last update: **2024/06/07 02:53**

