Nodule of the vermis



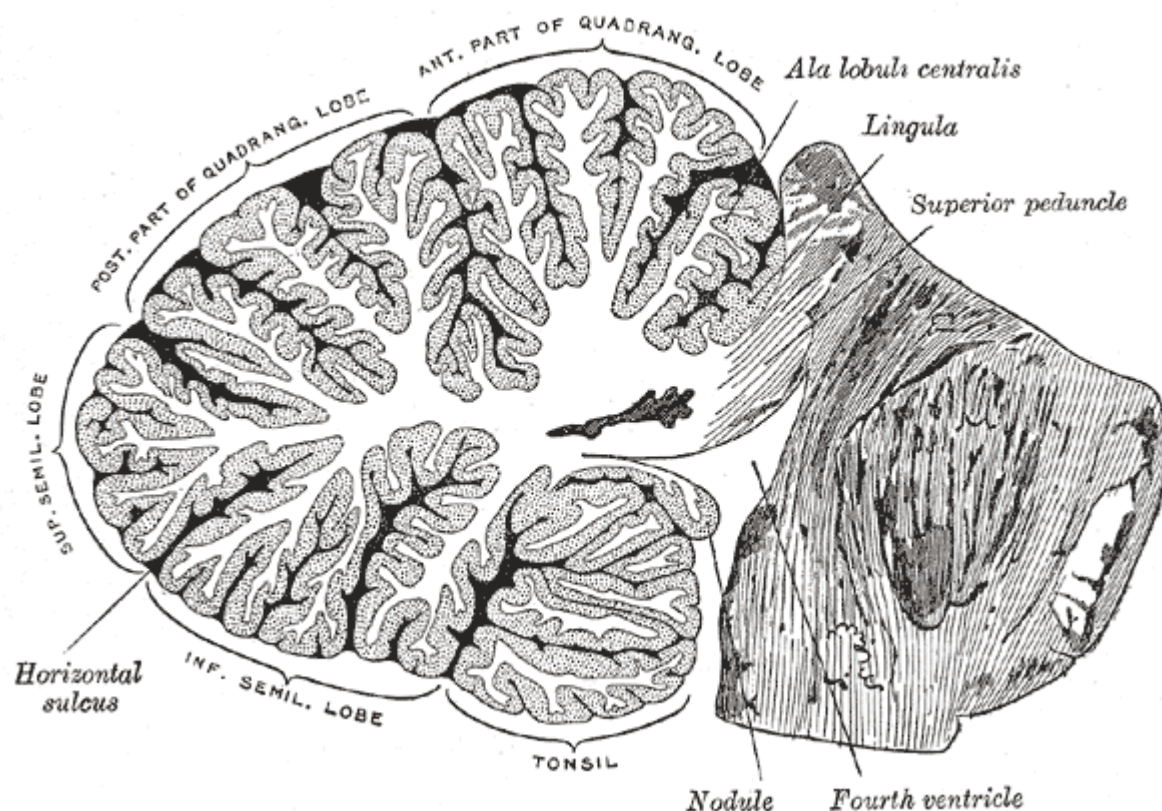

The nodule (nodular lobe), or anterior end of the inferior [vermis](#), abuts against the [roof of fourth ventricle](#), and can only be distinctly seen after the [cerebellum](#) has been separated from the [medulla oblongata](#) and [pons](#).

On either side of the nodule is a thin layer of white substance, named the [posterior medullary velum](#).

It is semilunar in form, its convex border being continuous with the white substance of the cerebellum; it extends on either side as far as the [flocculus](#).

From:

<https://neurosurgerywiki.com/wiki/> - **Neurosurgery Wiki**

Permanent link:

<https://neurosurgerywiki.com/wiki/doku.php?id=nodule>

Last update: **2024/06/07 02:53**

