The **orbital floor** is continuous with the medial wall, except in the most anterior part, where the floor is perforated by the **nasolacrimonal canal** (NLC).



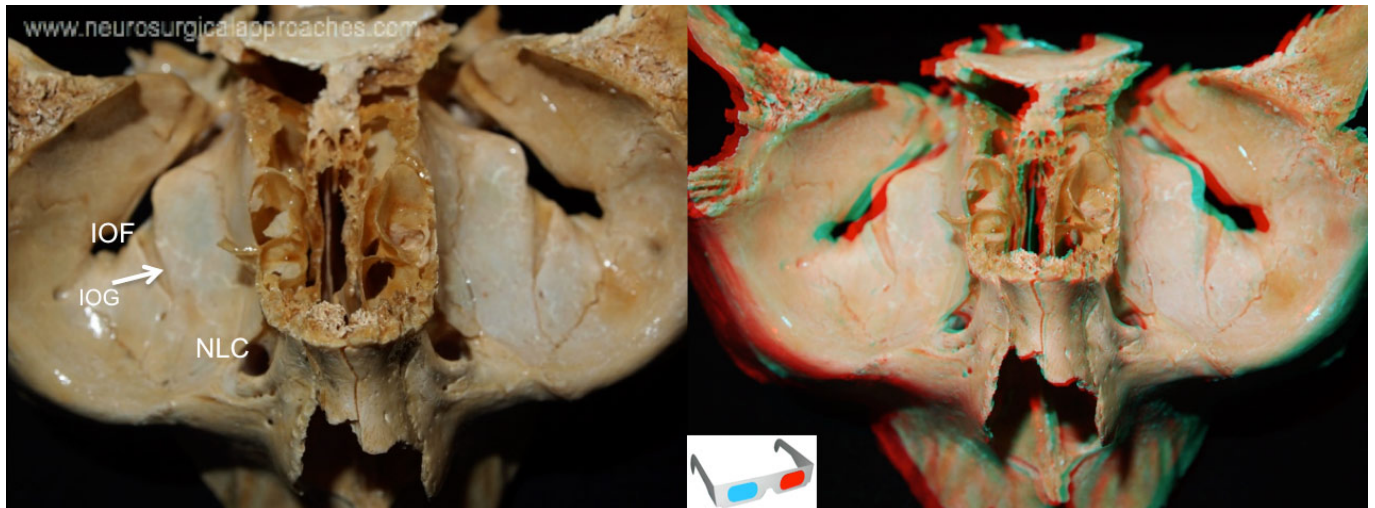

<http://www.3dneuroanatomy.com/wp-content/uploads/2014/12/orb3.jpg>

From:

<https://neurosurgerywiki.com/wiki/> - Neurosurgery Wiki

Permanent link:

https://neurosurgerywiki.com/wiki/doku.php?id=nasolacrimonal_canal

Last update: 2024/06/07 02:57

