The nasion (nā'zē ān') is the intersection of the frontal bone and two nasal bones of the human skull. Its manifestation on the visible surface of the face is a distinctly depressed area directly between the eyes, just superior to the bridge of the nose.



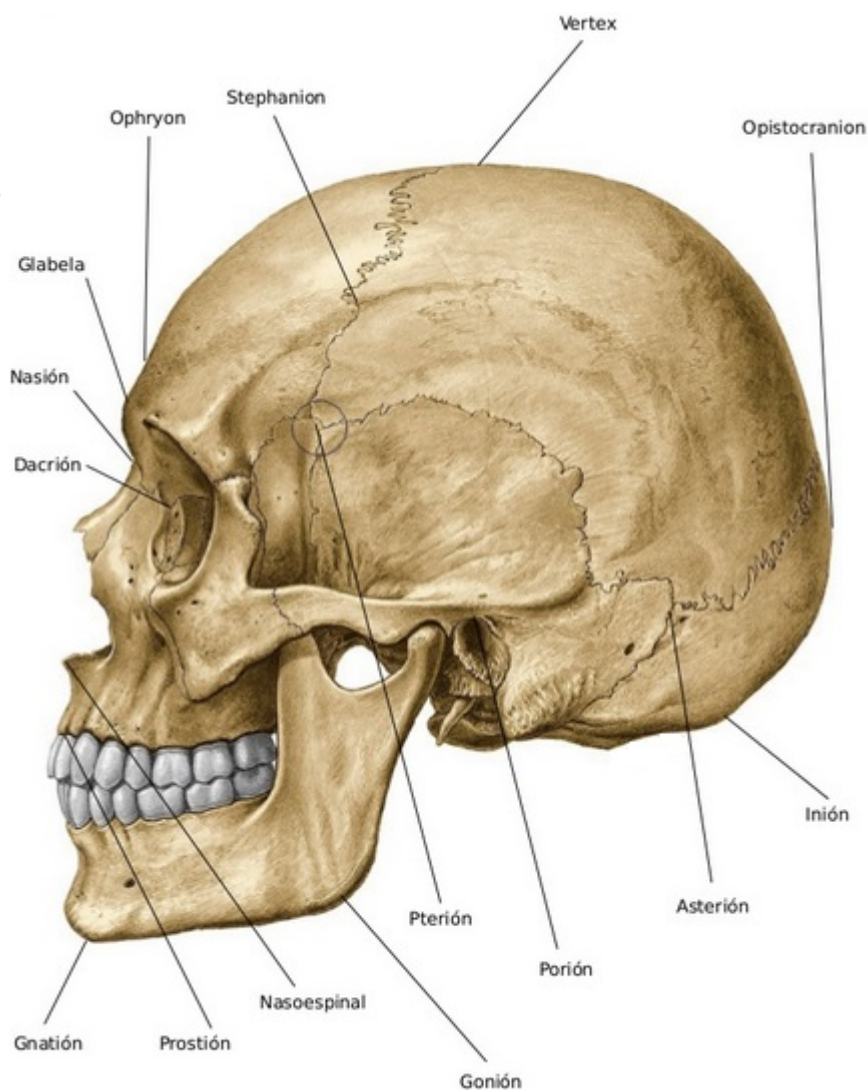

It is a cephalometric landmark that is just inferior to the glabella.

From:

<https://neurosurgerywiki.com/wiki/> - **Neurosurgery Wiki**

Permanent link:

<https://neurosurgerywiki.com/wiki/doku.php?id=nasion>

Last update: **2024/06/07 02:49**

