Medial Cortical Surface



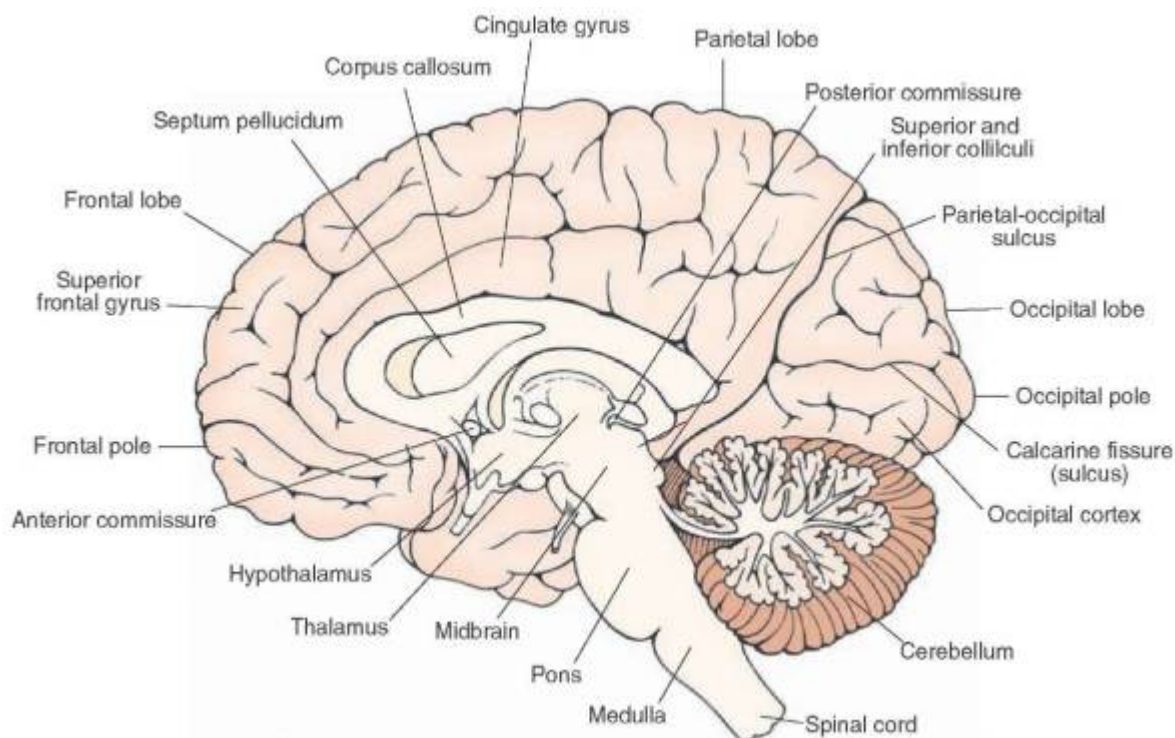

The [cingulate sulcus](#) terminates posteriorly in the [pars marginalis](#).

From:

<https://neurosurgerywiki.com/wiki/> - **Neurosurgery Wiki**

Permanent link:

https://neurosurgerywiki.com/wiki/doku.php?id=medial_cortical_surface

Last update: **2024/06/07 02:51**

