M2 segment of the middle cerebral artery

- [Opercular Perivascular Space Mimicking a Space-Occupying Brain Lesion: A Short Case Series](#)
- [M2 vessel occlusion characteristics and outcome after endovascular therapy: A post-hoc pooled analysis of MR CLEAN MED, NO-IV and LATE](#)
- [Effects of body mass index on functional outcomes in patients with acute cerebral large vessel occlusion](#)
- [Treatment outcomes of successful M1 versus M2 thrombectomy for low-ASPECTS stroke patients](#)
- [Association between M1 tortuosity and intracranial hemorrhage after mechanical thrombectomy using a stent retriever for M2 occlusions](#)
- [Intra-Sylvian versus intracerebral haematoma associated with ruptured middle cerebral artery aneurysm: initial and follow-up imaging features](#)
- [Comparing clinical outcomes in patients with M2 middle cerebral artery segment occlusions of different stroke etiologies who undergo endovascular treatment: A retrospective study](#)
- [Insular branch resembling lenticulostriate artery from M2 inferior trunk of middle cerebral artery: cadaver anatomic study](#)



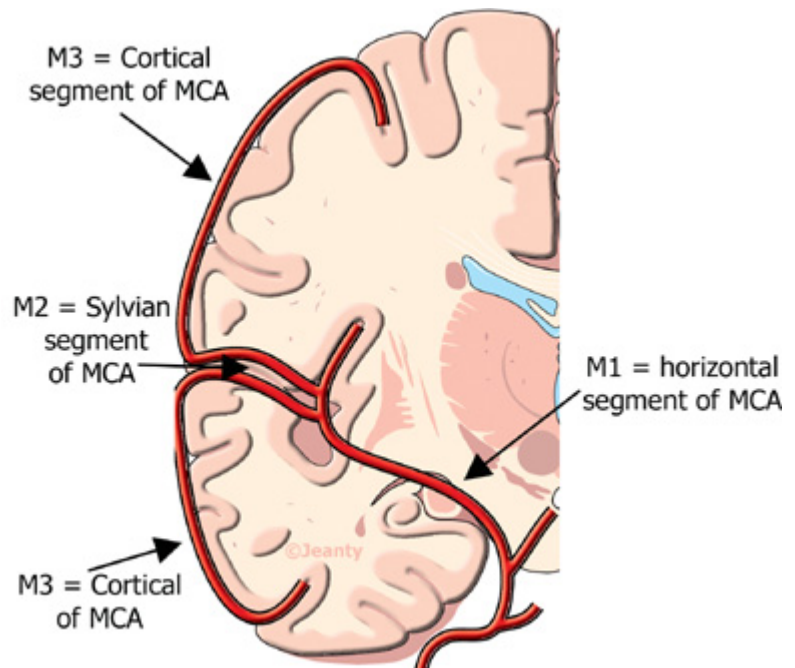

[Middle cerebral artery](#) trunks from bifurcation to emergence from [Sylvian fissure](#).

the superior M2 trunk does not give any branches to the [temporal lobe](#)

M2: from bi (tri) furcation to origin of cortical branches (circular sulcus of [insula](#)); also known as insular segment.

The vascular supply of the [insula](#) is mainly provided by the M2 segment of the [middle cerebral artery](#), which constitutes a substantial obstacle to any open or stereotactic procedure aiming at the insular region.

The long insular arteries originate from the insular portion of the middle cerebral artery and supply the [corona radiata](#) and the descending [motor tract](#).

Middle cerebral artery M2 segment occlusion

[Middle cerebral artery M2 segment occlusion.](#)

Pathology

[Middle cerebral artery M2 segment aneurysm](#)

From:
<https://neurosurgerywiki.com/wiki/> - Neurosurgery Wiki

Permanent link:
https://neurosurgerywiki.com/wiki/doku.php?id=m2_segment_of_the_middle_cerebral_artery

Last update: **2025/05/23 21:21**

