Lenticular nucleus

The lentiform nucleus or lenticular nucleus comprises the [putamen](#) and the [globus pallidus](#) within the [basal ganglia](#). It is a large, cone-shaped mass of gray matter just lateral to the [internal capsule](#).



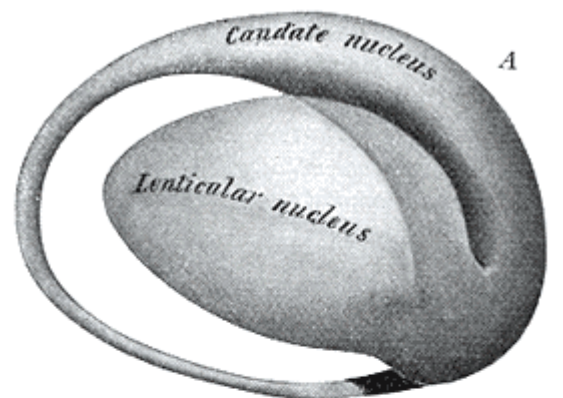

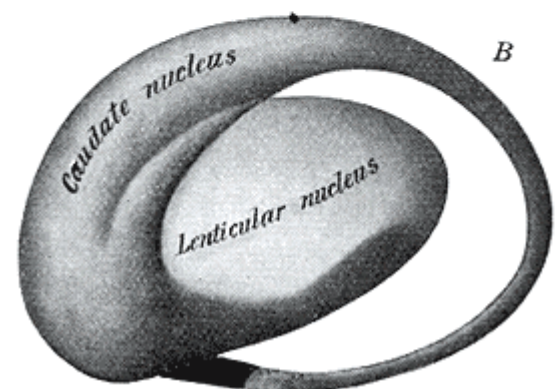

From:
<https://neurosurgerywiki.com/wiki/> - **Neurosurgery Wiki**

Permanent link:
https://neurosurgerywiki.com/wiki/doku.php?id=lenticular_nucleus

Last update: **2024/06/07 02:59**

