Lateral rectus muscle

The lateral rectus muscle is a muscle in the [orbit](#). It is one of six extraocular muscles that control the movements of the eye (abduction in this case). Its function is to bring the pupil away from the midline of the body.



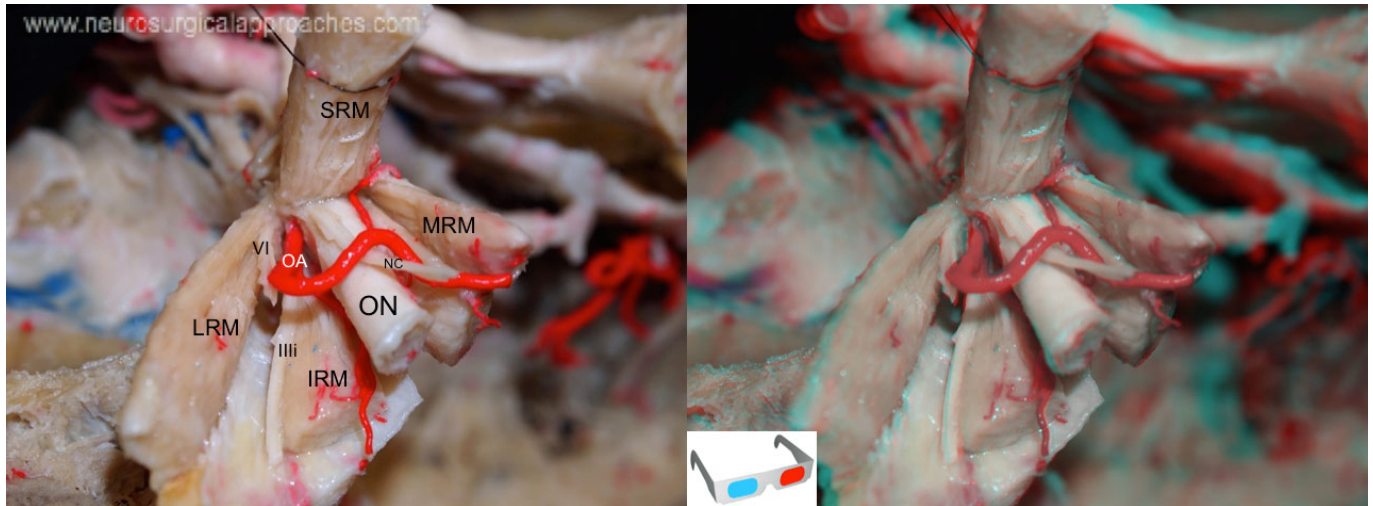

<http://www.3dneuroanatomy.com/wp-content/uploads/2014/12/orb15.jpg>

From:

<https://neurosurgerywiki.com/wiki/> - Neurosurgery Wiki

Permanent link:

https://neurosurgerywiki.com/wiki/doku.php?id=lateral_rectus_muscle

Last update: **2024/06/07 02:52**

