Lambdoid suture



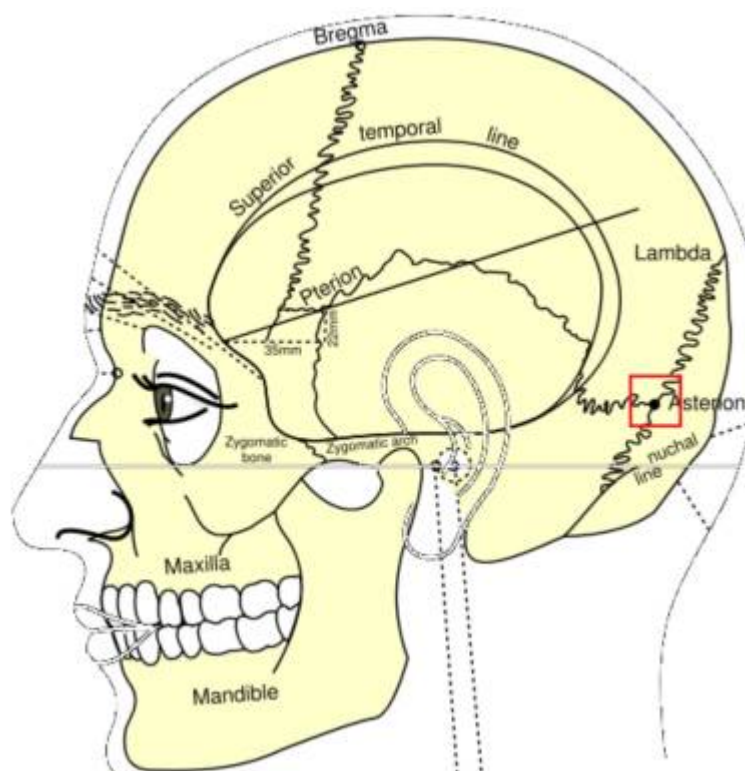

The lambdoid [suture](#) (or lambdoidal suture) is a dense, fibrous connective tissue joint on the posterior aspect of the skull that connects the [parietal bones](#) with the [occipital bone](#). It is continuous with the [occipitomastoid suture](#).

Its name comes from its lambda-like shape.

From:

<https://neurosurgerywiki.com/wiki/> - **Neurosurgery Wiki**

Permanent link:

https://neurosurgerywiki.com/wiki/doku.php?id=lambdoid_suture

Last update: **2024/06/07 02:51**

