Lacrimal foramen

The lacrimal foramen (LF), which transmits the recurrent meningeal branch of the [ophthalmic artery](#), is located anterior to the [superior orbital fissure](#) along the superior edge of the lateral wall, on the anterolateral part of the intraorbital surface of the lateral wall are the [zygomaticofacial foramen](#) (ZF) and [zygomaticotemporal foramen](#) (ZT) crossed by the [zygomaticofacial nerve](#) and [zygomaticotemporal nerve](#), which exit the external surface of the [zygoma](#) to reach the skin of the cheek and temple.



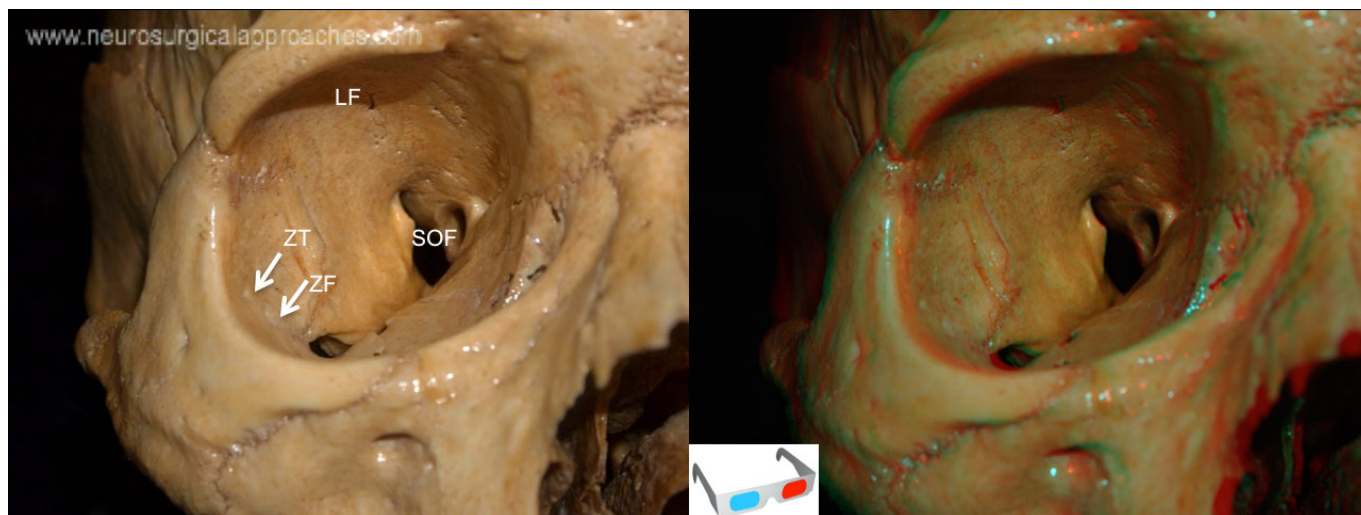

<http://www.3dneuroanatomy.com/wp-content/uploads/2014/12/orb4.jpg>

From:

<https://neurosurgerywiki.com/wiki/> - **Neurosurgery Wiki**

Permanent link:

https://neurosurgerywiki.com/wiki/doku.php?id=lacrimal_foramen

Last update: **2024/06/07 02:52**

