Intraoccipital sulcus

The term intra-occipital sulcus refers to one of several small sulci bordering the [superior occipital gyrus](#) (human) (Stedman's-2006). It is a caudal continuation of the intraparietal sulcus (Duvernoy-1992).



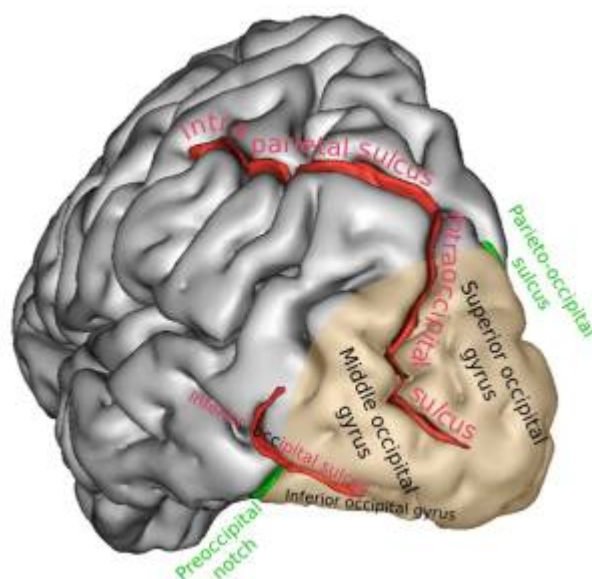

From:

<https://neurosurgerywiki.com/wiki/> - **Neurosurgery Wiki**

Permanent link:

https://neurosurgerywiki.com/wiki/doku.php?id=intraoccipital_sulcus

Last update: **2024/06/07 02:57**

