Intermediolateral gray nucleus



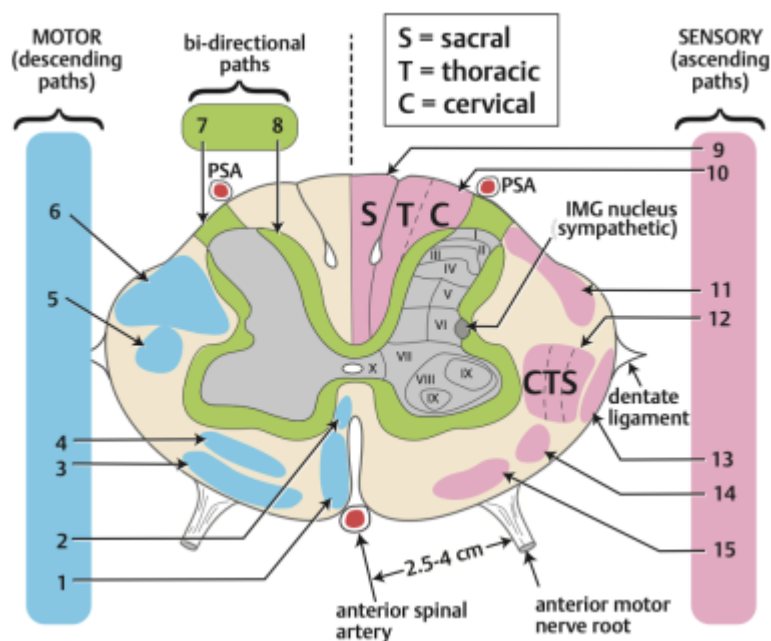

The intermediolateral gray nucleus is only present from T1 to $\approx$ L1 or L2 where there are sympathetic [thoracolumbar outflow] nuclei). It is schematically divided into ascending and descending halves; however, in actuality, ascending and descending paths coexist on both sides.

From:

<https://neurosurgerywiki.com/wiki/> - Neurosurgery Wiki

Permanent link:

https://neurosurgerywiki.com/wiki/doku.php?id=intermediolateral_gray_nucleus&rev=1751327524

Last update: 2025/06/30 23:52

