The **infraorbital groove** (IOG) leads forward out of the **inferior orbital fissure** to cross the **orbital floor** to reach the **infraorbital canal**, which ends below the lower **orbital rim** in the **infraorbital foramen**.



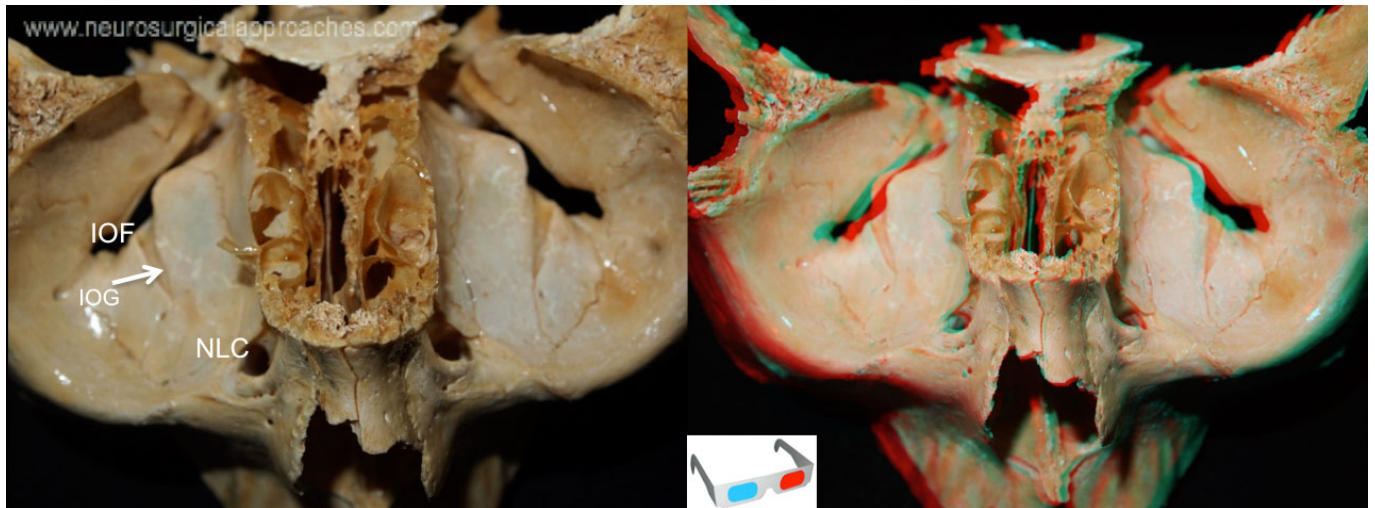

<http://www.3dneuroanatomy.com/wp-content/uploads/2014/12/orb3.jpg>

From:

<https://neurosurgerywiki.com/wiki/> - **Neurosurgery Wiki**

Permanent link:

https://neurosurgerywiki.com/wiki/doku.php?id=infraorbital_groove

Last update: **2024/06/07 02:52**

