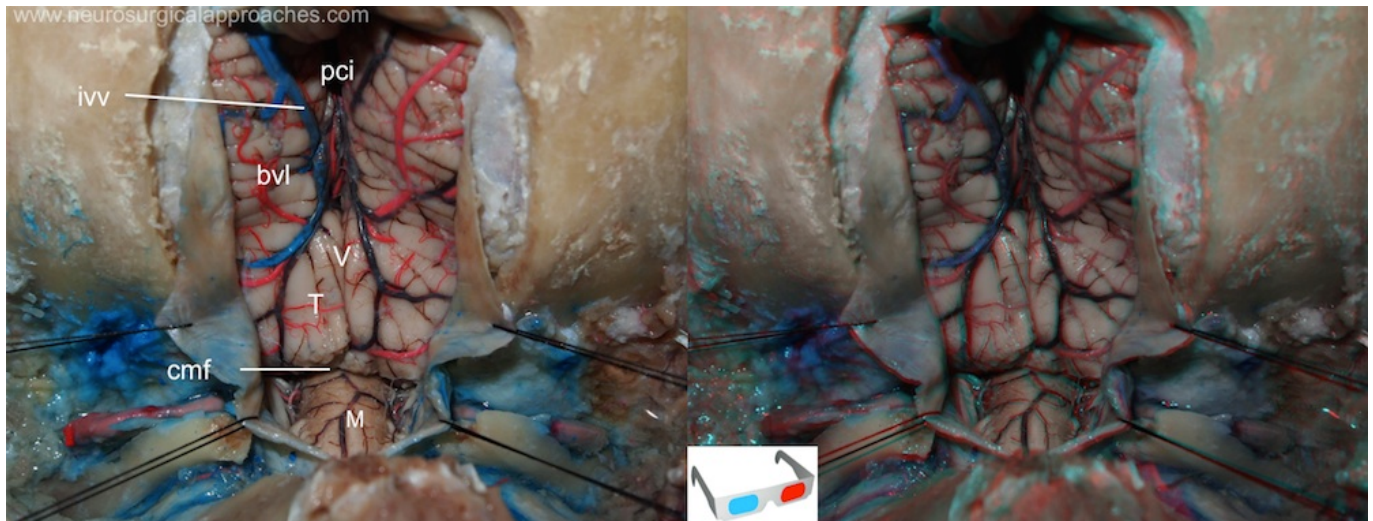




<http://www.3dneuroanatomy.com/wp-content/uploads/2013/03/tva9.jpg>

bvl: biventral lobule; cmf: cerebellomedullary fissure Ivv: inferior vermin vein; pci: posterior cerebellar notch or incisura; T: tonsil; V: vallecula; M: medulla.

From:

<https://neurosurgerywiki.com/wiki/> - **Neurosurgery Wiki**

Permanent link:

https://neurosurgerywiki.com/wiki/doku.php?id=inferior_vermin_vein

Last update: **2024/06/07 02:59**

