Inferior semilunar lobule



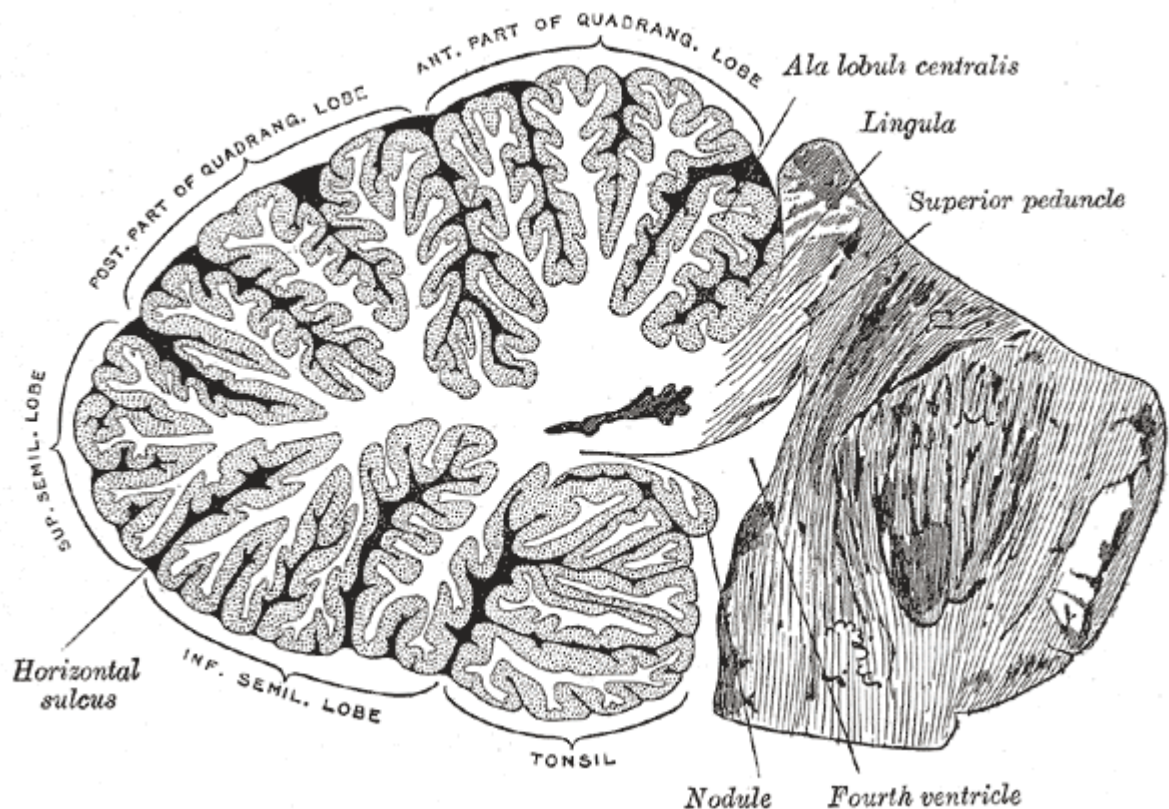

The part of the superior surface of the [cerebellar hemisphere](#) lying behind the [horizontal fissure](#).
 Synonym(s): lobulus semilunaris inferior [TA], crus II, posterior lunate lobule

From:

<https://neurosurgerywiki.com/wiki/> - **Neurosurgery Wiki**

Permanent link:

https://neurosurgerywiki.com/wiki/doku.php?id=inferior_semilunar_lobule

Last update: **2024/06/07 02:50**

