Inferior frontal sulcus



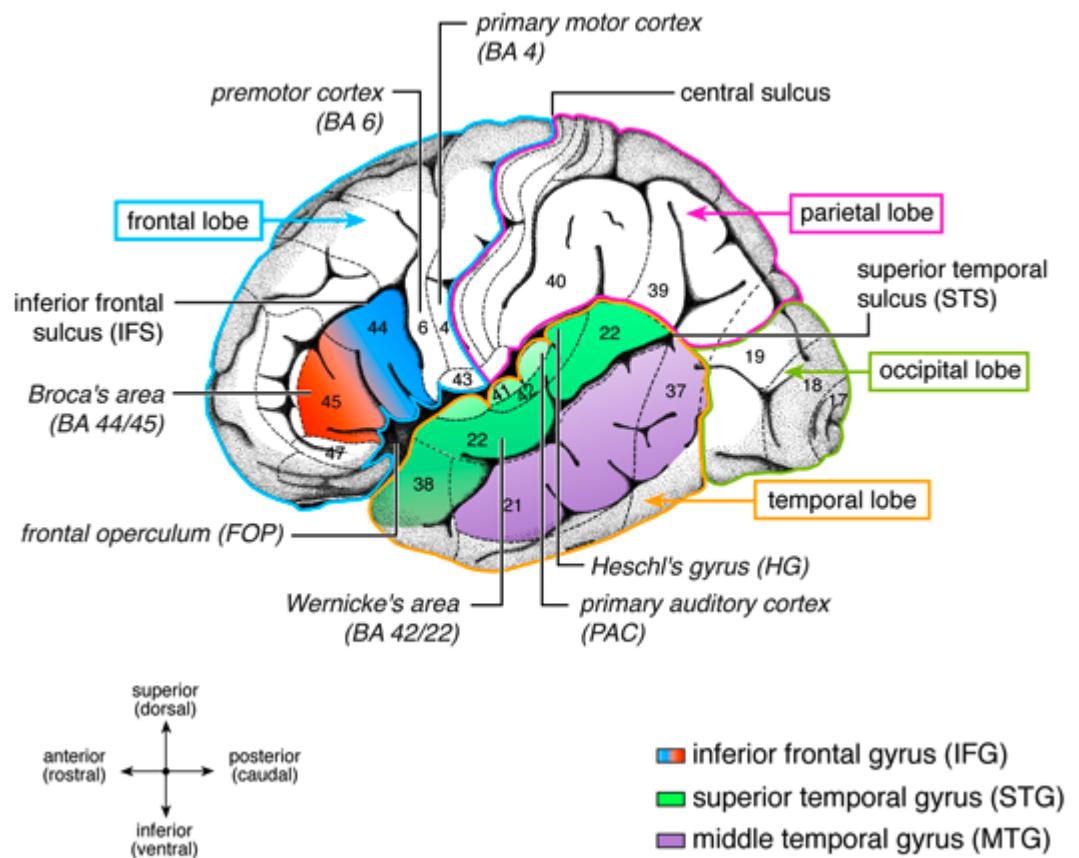

The borders of the **middle frontal gyrus** are the **inferior frontal sulcus** below; the **superior frontal sulcus** above; and the **precentral sulcus** behind.

From:
<https://neurosurgerywiki.com/wiki/> - Neurosurgery Wiki

Permanent link:
https://neurosurgerywiki.com/wiki/doku.php?id=inferior_frontal_sulcus

Last update: **2024/06/07 02:52**

