Inferior fovea

A small depression in the limiting sulcus of the **rhomboid fossa** (sulcus limitans [TA]) below the medullary striae of either side, generally lateral to the hypoglossal and vagal trigones. Synonym(s): fovea inferior [TA]



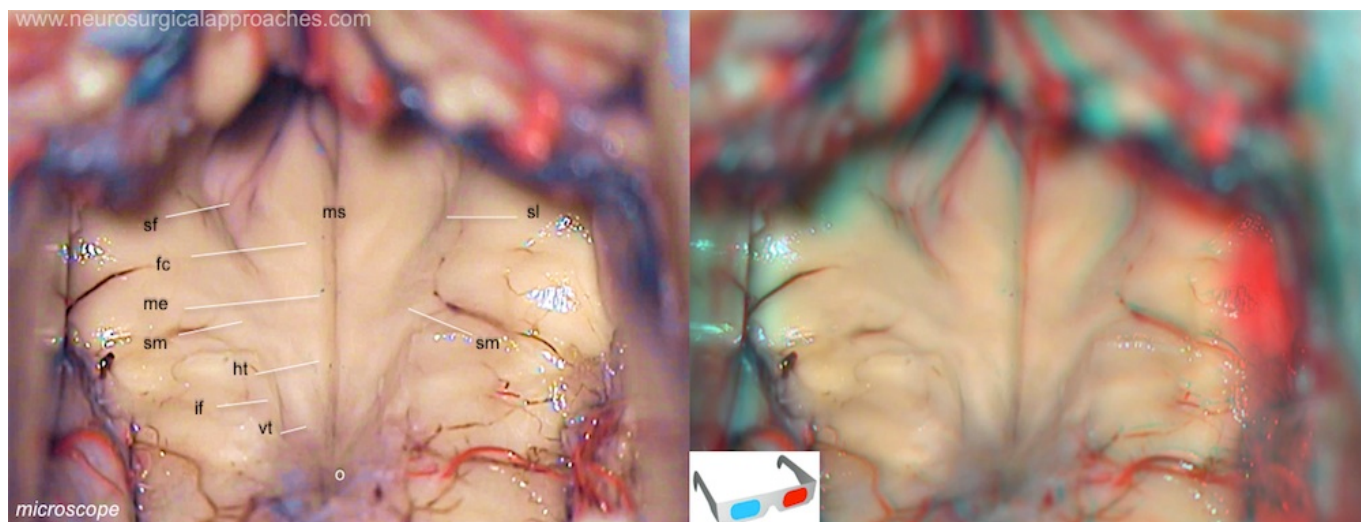

Floor of the fourth ventricle: fc: facial colliculus; ht: hypoglossal triangle; if: inferior fovea; me: medial eminence; ms: median sulcus; o: obex; sf: superior fovea; sl: sulcus limitans; sm: medullary striae of fourth ventricle; vt: vagal triangle.

From:

<https://neurosurgerywiki.com/wiki/> - **Neurosurgery Wiki**

Permanent link:

https://neurosurgerywiki.com/wiki/doku.php?id=inferior_fovea

Last update: **2024/06/07 02:57**

