

47-year-old male

Medical history:

Endobronchial [tuberculosis](#) on LSD in with hepatic tuberculosis and secondary cholestasis.

Ulcerative Colitis

[Ankylosing spondylitis](#), [HLA-B27](#), with axial and peripheral involvement diagnosed at 14 years of age.

[Psoriasis](#).

* Recurrent renal ureteral colic. Lithiasis in the right renal calyx under follow-up by Urology. CT 12/10/2020 presents 6 mm left lithiasis. Last consultation with Urology on 01/29/2020. No surgical history.

Usual treatment: ([Mesalazine](#)) ([Adalimumab](#))

He came due to cervical pain of 5 days of evolution that radiated to the occipital area and right eye.



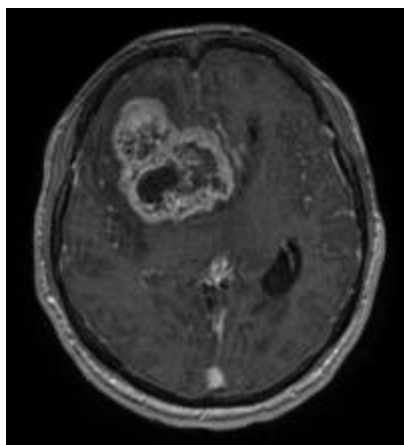

Intracranial tuberculoma

Brain MRI: Large right frontal intraaxial lesion highly suggestive of a high-grade glial neoplasm of the glioblastoma multiforme type with a small satellite lesion in the adjacent right basal ganglia.

Cervical spine MRI: small posteromedial protrusion of C3/C4 disc.

From:

<https://neurosurgerywiki.com/wiki/> - **Neurosurgery Wiki**

Permanent link:

<https://neurosurgerywiki.com/wiki/doku.php?id=i13377>

Last update: **2024/06/07 02:52**

