Fundus

Lateral end of the **internal auditory meatus**, the wall of which is formed by the thin cribriform plate of bone separating the cochlea and vestibule from the internal acoustic meatus; a **transverse crest** divides the fundus into two regions; in the superior region are located the facial nerve area and the superior vestibular area; in the inferior region are located the cochlear area, inferior vestibular area, and singular foramen.



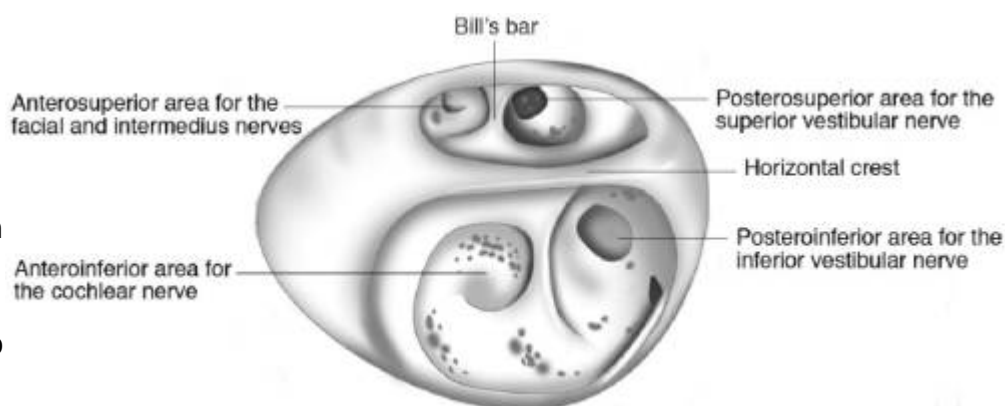

see also [Aneurysm fundus](#)

From:

<https://neurosurgerywiki.com/wiki/> - **Neurosurgery Wiki**

Permanent link:

<https://neurosurgerywiki.com/wiki/doku.php?id=fundus>

Last update: **2024/06/07 02:59**

