Frontosphenoidal suture



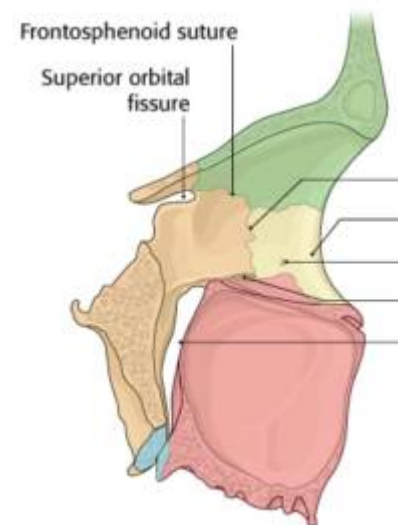

The sphenofrontal suture is the transverse suture that is contiguous with the sphenothmoidal suture. It is a plane type suture between the anterior margin of the lesser wings of the sphenoid and the posterior margin of the horizontal orbital plates of the frontal bone. Latin *Sutura sphenofrontalis*

From:

<https://neurosurgerywiki.com/wiki/> - **Neurosurgery Wiki**

Permanent link:

https://neurosurgerywiki.com/wiki/doku.php?id=frontosphenoidal_suture

Last update: **2024/06/07 02:49**

