Cribriform plate



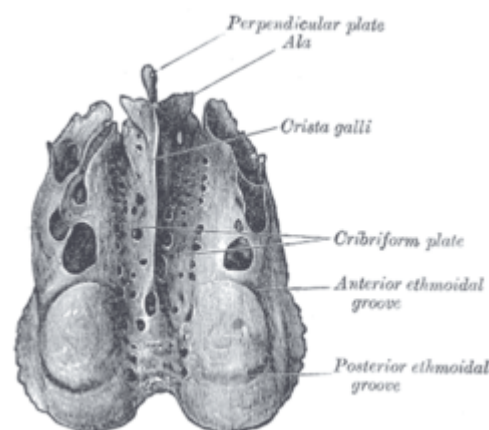

The cribriform plate of the [ethmoid bone](#) (horizontal lamina) is received into the ethmoidal notch of the [frontal bone](#) and roofs in the nasal cavities.

Lesions that involve the cribriform plate include [olfactory groove meningioma](#), [esthesioneuroblastoma](#), adenocarcinoma, squamous cell carcinoma, sinonasal undifferentiated carcinoma, mucosal melanoma and many others.

[Planum sphenoidale meningiomas](#) are [anterior cranial fossa meningiomas](#), overlying the area of the [cribriform plate](#) of the [ethmoid bone](#), [sphenofrontal suture](#), and [planum sphenoidale](#).

From:
<https://neurosurgerywiki.com/wiki/> - **Neurosurgery Wiki**

Permanent link:
https://neurosurgerywiki.com/wiki/doku.php?id=cribriform_plate

Last update: **2024/06/07 03:00**

