Hypoplasia refers to a thin corpus callosum. On a mid-line view of the brain, the structure may extend through the entire area front-to-back as would a typical corpus callosum, but it looks notably thinner. It is unclear in this case if the callosal nerve fibers are fully functional and just limited in number, or if they are both less plentiful and more dysfunctional.



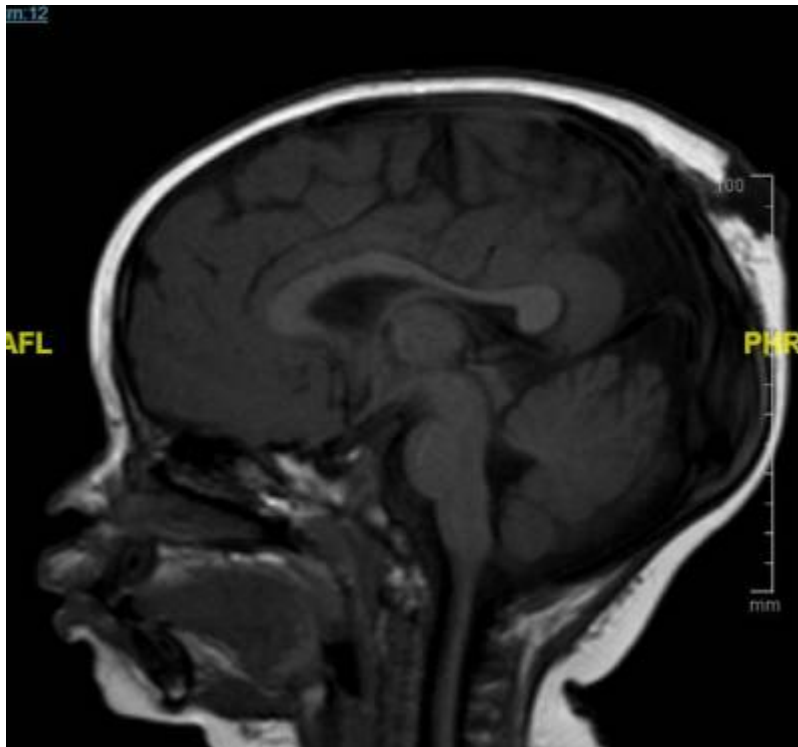

From:

<https://neurosurgerywiki.com/wiki/> - Neurosurgery Wiki

Permanent link:

https://neurosurgerywiki.com/wiki/doku.php?id=corpus_callosum_hypoplasia

Last update: **2024/06/07 02:53**

