Las columnas anteriores del fornix se comunican con núcleos hipotalámicos posteriores llamados **cuerpos mamilares**.



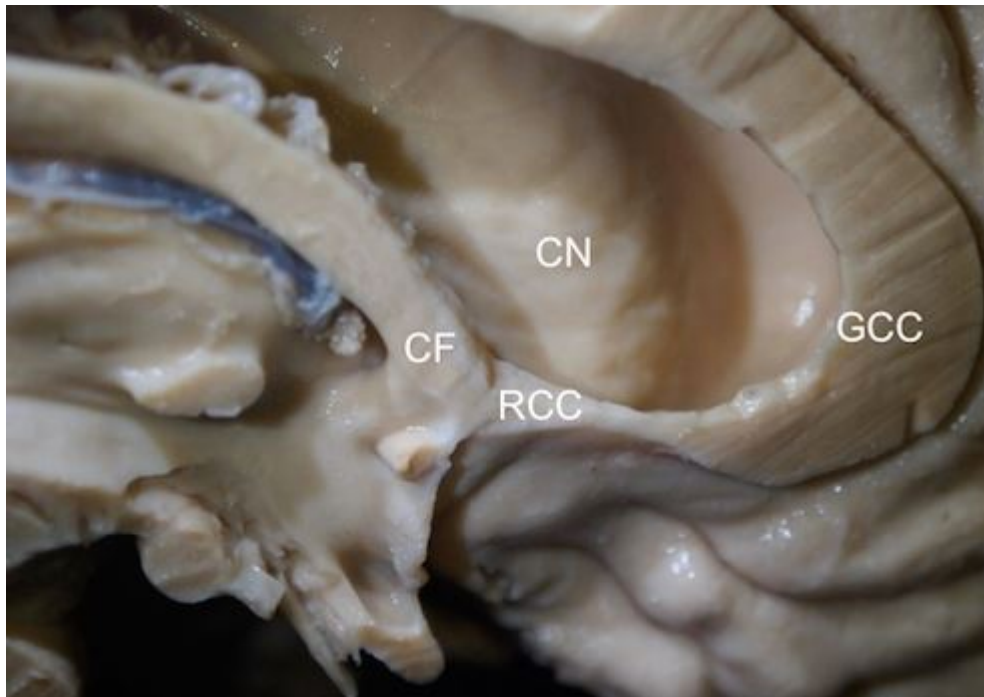

CF Vision sagital



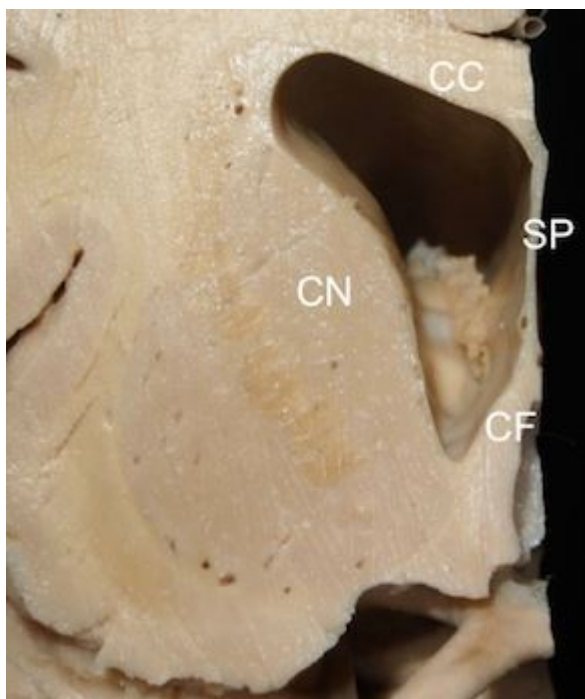

Visión coronal ¹⁾

¹⁾

<http://neurosurgicalapproaches.com>

From:

<https://neurosurgerywiki.com/wiki/> - **Neurosurgery Wiki**

Permanent link:

https://neurosurgerywiki.com/wiki/doku.php?id=columna_anterior_del_fornix

Last update: **2025/03/10 14:51**

