Cingulate sulcus

The cingulate sulcus is a sulcus (brain fold) on the medial wall of the cerebral cortex. The [frontal lobe](#) and [parietal lobe](#) are separated from the [cingulate gyrus](#) by the cingulate sulcus.



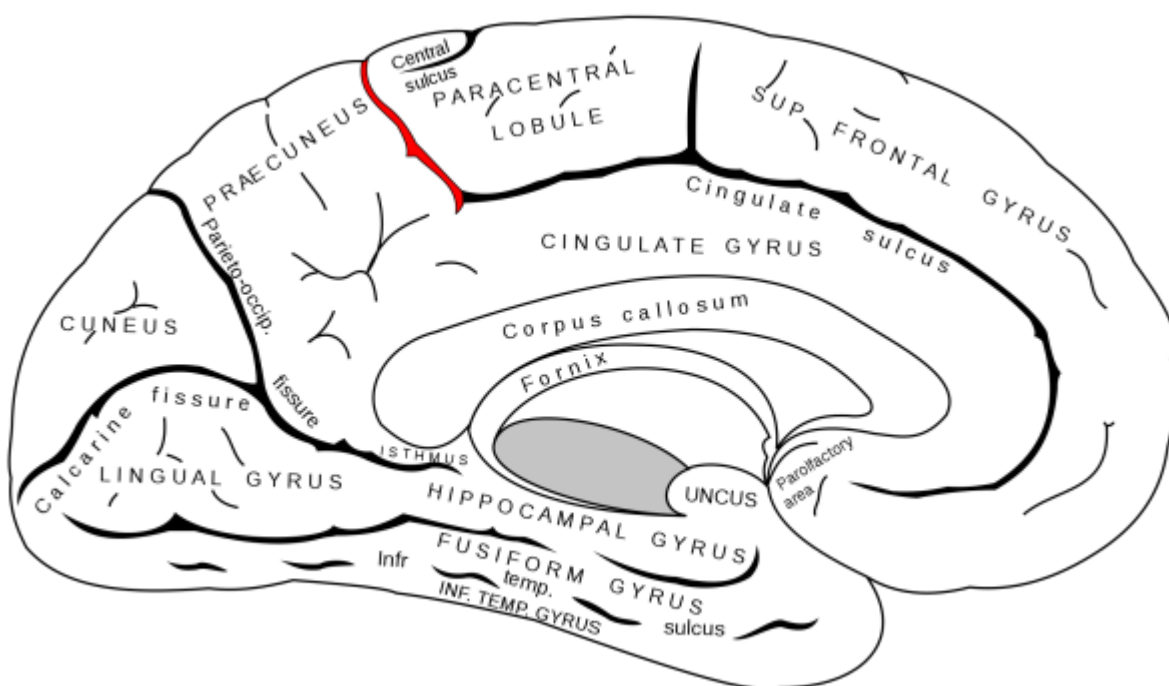

The cingulate sulcus terminates posteriorly in the [pars marginalis](#)

From:

<https://neurosurgerywiki.com/wiki/> - **Neurosurgery Wiki**

Permanent link:

https://neurosurgerywiki.com/wiki/doku.php?id=cingulate_sulcus

Last update: **2025/05/13 02:07**

