

Cervical spinal meningioma

Latest PubMed cervical spinal meningioma-Related Articles

- [Pulsed reduced dose rate radiotherapy: a narrative review](#)
- [Massive Foramen Magnum Meningioma Mimicking a Stroke](#)
- [Surgical Management of a Painful Temporal Bone En Plaque Meningioma: A Case Report and Review of the Literature](#)
- [Parapharyngeal space meningioma](#)
- [Heterotopic calcification in a child presenting as acute on chronic myelopathy](#)
- [Cervical vertebral metastases from a recurrent intracranial anaplastic meningioma: illustrative case](#)
- [Near-Infrared Photoimmunotherapy in Brain Tumors-An Unexplored Frontier](#)
- [Impact of Tumor Characteristics on Endoscopic Endonasal Approach to Tuberculum Sellae and Planum Sphenoidale Meningiomas: Single Center Experience](#)

see also [Spinal Meningioma](#).

Classification

[Cervical spinal intradural meningioma](#).

[Cervical spinal extradural meningioma](#).

see also [Spinal meningioma classification](#).

Case report from the HGUA

81 years old male Ex-smoker for over 25 years

Chronic Treatment: [NORTRIPTYLINE](#)

Cataracts x2 Left inguinal hernia Right meniscus

The patient reported a progressive sensation of decreased mobility, particularly in fine movements of the fingers of the left hand, accompanied by a decrease in sensitivity.

[Extrasystoles](#): Noted, with a heart rate of 51 bpm

Neurological Evaluation:

[Paresthesias](#) and [clumsiness](#) in manual skills.

EMG ([Electromyography](#)): Revealing mild to moderate radiculopathy at the C6-C7 level and mild radiculopathy at the C8-T1 level.

Diagnostic Imaging:



MRI of the cervical spine conducted with gadolinium revealed a probable [cervical spinal meningioma](#).



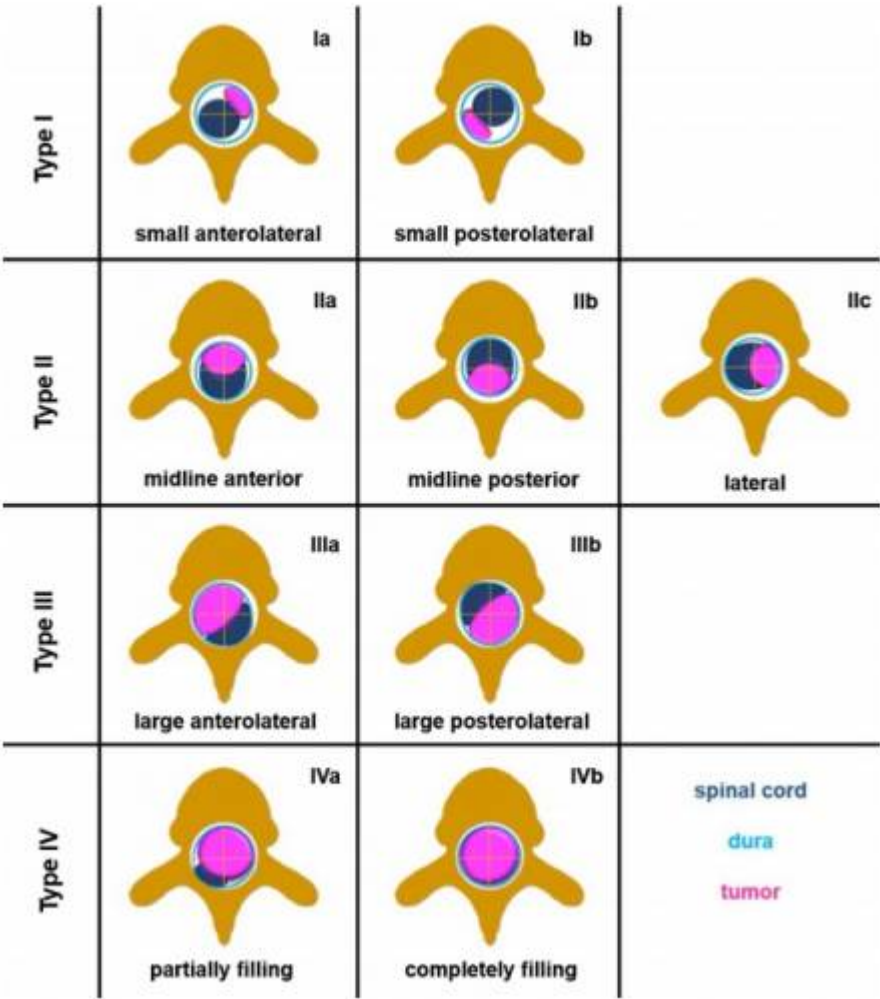

IIIB

This case report outlines the clinical presentation, diagnostic findings, and initial management approach for an 81-year-old male with a cervical meningioma.

From:
<https://neurosurgerywiki.com/wiki/> - **Neurosurgery Wiki**

Permanent link:
https://neurosurgerywiki.com/wiki/doku.php?id=cervical_spinal_meningioma

Last update: **2024/06/07 02:51**