Traversing the [insular cortex](#) and dividing it into an anterior part, the gyri brevi, and a posterior part, the gyri longi.



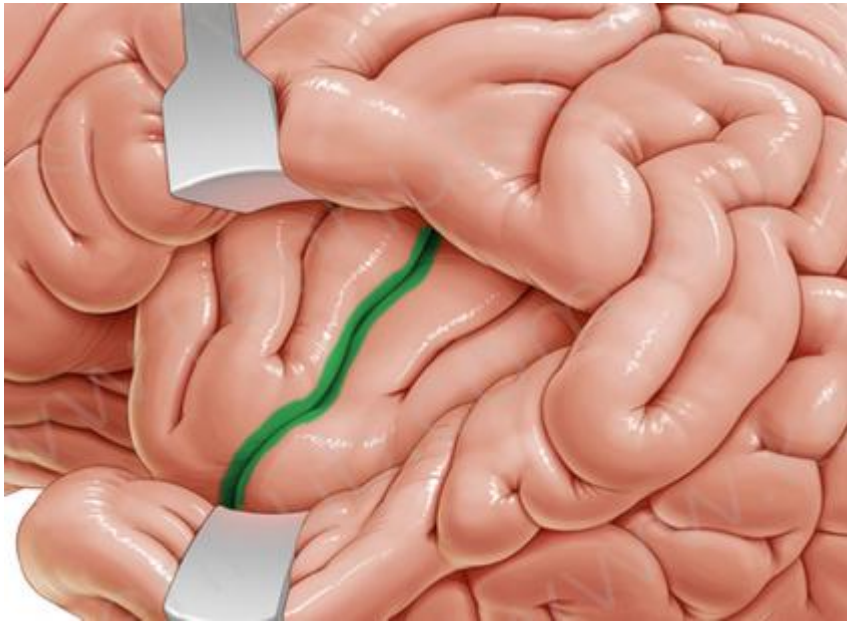

From:

<https://neurosurgerywiki.com/wiki/> - **Neurosurgery Wiki**

Permanent link:

https://neurosurgerywiki.com/wiki/doku.php?id=central_sulcus_of_insula

Last update: **2024/06/07 02:56**

