The central lobule is a small square lobule, situated in the [anterior cerebellar notch](#). It overlaps the [lingula](#), from which it is separated by the precentral fissure; laterally, it extends along the upper and anterior part of each hemisphere, where it forms [ala of central lobule](#)



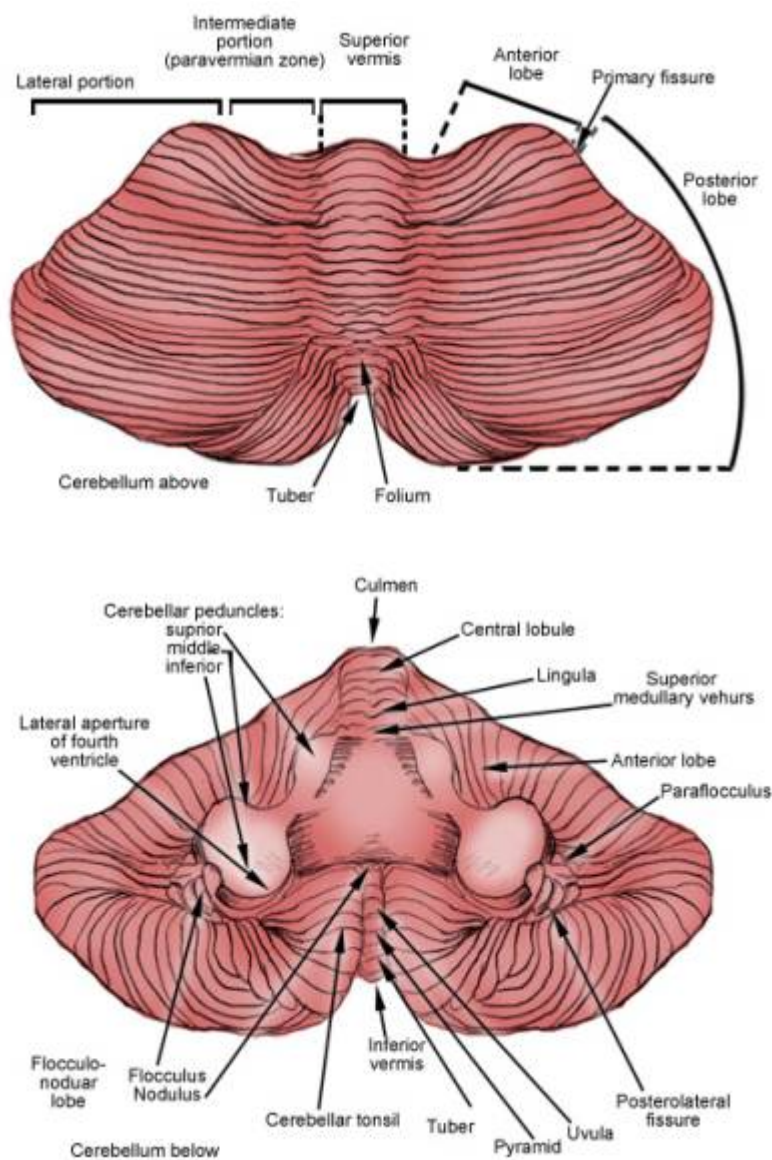

From:

<https://neurosurgerywiki.com/wiki/> - **Neurosurgery Wiki**

Permanent link:

https://neurosurgerywiki.com/wiki/doku.php?id=central_lobule

Last update: **2024/06/07 02:57**

