C5-C6



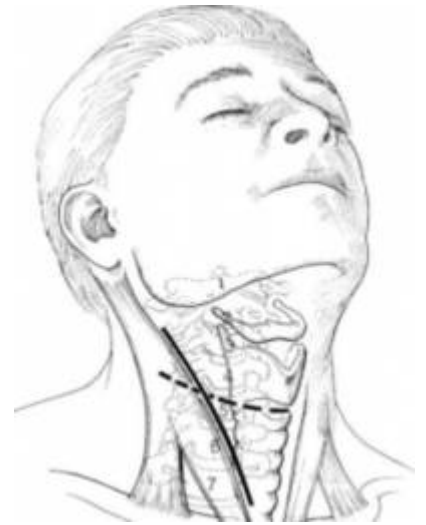

A standard transcervical approach centered on the [C5-C6 disc space](#), where the [common carotid artery](#) splayed most from the midline, allowed for facilitated visualization and mobilization of the vessels.

From:

<https://neurosurgerywiki.com/wiki/> - **Neurosurgery Wiki**

Permanent link:

<https://neurosurgerywiki.com/wiki/doku.php?id=c5-c6>

Last update: **2024/06/07 02:58**

